World J Clin Cases 2021 November 16; 9(32): 9699-10051





Contents

Thrice Monthly Volume 9 Number 32 November 16, 2021

REVIEW

9699 Emerging role of long noncoding RNAs in recurrent hepatocellular carcinoma

Fang Y, Yang Y, Li N, Zhang XL, Huang HF

MINIREVIEWS

9711 Current treatment strategies for patients with only peritoneal cytology positive stage IV gastric cancer

Bausys A, Gricius Z, Aniukstyte L, Luksta M, Bickaite K, Bausys R, Strupas K

ORIGINAL ARTICLE

Case Control Study

9722 Botulinum toxin associated with fissurectomy and anoplasty for hypertonic chronic anal fissure: A casecontrol study

D'Orazio B, Geraci G, Famà F, Terranova G, Di Vita G

9731 Correlation between circulating endothelial cell level and acute respiratory distress syndrome in postoperative patients

Peng M, Yan QH, Gao Y, Zhang Z, Zhang Y, Wang YF, Wu HN

Retrospective Study

9741 Effects of early rehabilitation in improvement of paediatric burnt hands function

Zhou YQ, Zhou JY, Luo GX, Tan JL

9752 Intracortical screw insertion plus limited open reduction in treating type 31A3 irreducible intertrochanteric fractures in the elderly

Huang XW, Hong GQ, Zuo Q, Chen Q

9762 Treatment effects and periodontal status of chronic periodontitis after routine Er:YAG laser-assisted therapy

Gao YZ, Li Y, Chen SS, Feng B, Wang H, Wang Q

9770 Risk factors for occult metastasis detected by inflammation-based prognostic scores and tumor markers in biliary tract cancer

Hashimoto Y, Ajiki T, Yanagimoto H, Tsugawa D, Shinozaki K, Toyama H, Kido M, Fukumoto T

9783 Scapular bone grafting with allograft pin fixation for repair of bony Bankart lesions: A biomechanical study

Lu M, Li HP, Liu YJ, Shen XZ, Gao F, Hu B, Liu YF

High-resolution computed tomography findings independently predict epidermal growth factor receptor 9792 mutation status in ground-glass nodular lung adenocarcinoma

Zhu P, Xu XJ, Zhang MM, Fan SF



Contents

Thrice Monthly Volume 9 Number 32 November 16, 2021

9804 Colorectal cancer patients in a tertiary hospital in Indonesia: Prevalence of the younger population and associated factors

Makmun D, Simadibrata M, Abdullah M, Syam AF, Shatri H, Fauzi A, Renaldi K, Maulahela H, Utari AP, Pribadi RR, Muzellina VN, Nursyirwan SA

9815 Association between Helicobacter pylori infection and food-specific immunoglobulin G in Southwest China

Liu Y, Shuai P, Liu YP, Li DY

9825 Systemic immune inflammation index, ratio of lymphocytes to monocytes, lactate dehydrogenase and prognosis of diffuse large B-cell lymphoma patients

Wu XB, Hou SL, Liu H

Clinical Trials Study

9835 Evaluating the efficacy of endoscopic sphincterotomy on biliary-type sphincter of Oddi dysfunction: A retrospective clinical trial

Ren LK, Cai ZY, Ran X, Yang NH, Li XZ, Liu H, Wu CW, Zeng WY, Han M

Observational Study

9847 Management of pouch related symptoms in patients who underwent ileal pouch anal anastomosis surgery for adenomatous polyposis

Gilad O, Rosner G, Brazowski E, Kariv R, Gluck N, Strul H

9857 Presepsin as a biomarker for risk stratification for acute cholangitis in emergency department: A singlecenter study

Zhang HY, Lu ZQ, Wang GX, Xie MR, Li CS

Prospective Study

9869 Efficacy of Yiqi Jianpi anti-cancer prescription combined with chemotherapy in patients with colorectal cancer after operation

Li Z, Yin DF, Wang W, Zhang XW, Zhou LJ, Yang J

META-ANALYSIS

Arthroplasty vs proximal femoral nails for unstable intertrochanteric femoral fractures in elderly patients: 9878 a systematic review and meta-analysis

Chen WH, Guo WX, Gao SH, Wei QS, Li ZQ, He W

CASE REPORT

9889 Synchronous multiple primary malignancies of the esophagus, stomach, and jejunum: A case report

Li Y, Ye LS, Hu B

9896 Idiopathic acute superior mesenteric venous thrombosis after renal transplantation: A case report

Zhang P, Li XJ, Guo RM, Hu KP, Xu SL, Liu B, Wang QL

9903 Next-generation sequencing technology for diagnosis and efficacy evaluation of a patient with visceral

П

leishmaniasis: A case report

Lin ZN, Sun YC, Wang JP, Lai YL, Sheng LX

Contents

Thrice Monthly Volume 9 Number 32 November 16, 2021

	•
9911	Cerebral air embolism complicating transbronchial lung biopsy: A case report
	Herout V, Brat K, Richter S, Cundrle Jr I
9917	Isolated synchronous Virchow lymph node metastasis of sigmoid cancer: A case report
	Yang JQ, Shang L, Li LP, Jing HY, Dong KD, Jiao J, Ye CS, Ren HC, Xu QF, Huang P, Liu J
9926	Clinical presentation and management of drug-induced gingival overgrowth: A case series
	Fang L, Tan BC
0025	
9935	Adult with mass burnt lime aspiration: A case report and literature review Li YY, Hou H.L. Dai R. Tan W. Zhao HW.
	Li XY, Hou HJ, Dai B, Tan W, Zhao HW
9942	Massive hemothorax due to intercostal arterial bleeding after percutaneous catheter removal in a multiple-trauma patient: A case report
	Park C, Lee J
9948	Hemolymphangioma with multiple hemangiomas in liver of elderly woman with history of gynecological malignancy: A case report
	Wang M, Liu HF, Zhang YZZ, Zou ZQ, Wu ZQ
9954	Rare location and drainage pattern of right pulmonary veins and aberrant right upper lobe bronchial branch: A case report
	Wang FQ, Zhang R, Zhang HL, Mo YH, Zheng Y, Qiu GH, Wang Y
9960	Respiratory failure after scoliosis correction surgery in patients with Prader-Willi syndrome: Two case reports
	Yoon JY, Park SH, Won YH
9970	Computed tomography-guided chemical renal sympathetic nerve modulation in the treatment of resistant hypertension: A case report
	Luo G, Zhu JJ, Yao M, Xie KY
9977	Large focal nodular hyperplasia is unresponsive to arterial embolization: A case report
	Ren H, Gao YJ, Ma XM, Zhou ST
9982	Fine-needle aspiration cytology of an intrathyroidal nodule diagnosed as squamous cell carcinoma: A case report
	Yu JY, Zhang Y, Wang Z
9990	Extensive abdominal lymphangiomatosis involving the small bowel mesentery: A case report
	Alhasan AS, Daqqaq TS
0007	Castrointestinal symptoms as the first sign of chronic granulomatous disease in a popular A case granular
9997	Gastrointestinal symptoms as the first sign of chronic granulomatous disease in a neonate: A case report Meng EY, Wang ZM, Lei B, Shang LH
10006	Screw penetration of the iliopsoas muscle causing late-onset pain after total hip arthroplasty: A case report
	Park HS, Lee SH, Cho HM, Choi HB, Jo S

III

Contents

Thrice Monthly Volume 9 Number 32 November 16, 2021

10013 Uretero-lumbar artery fistula: A case report

Chen JJ, Wang J, Zheng QG, Sun ZH, Li JC, Xu ZL, Huang XJ

10018 Rare mutation in MKRN3 in two twin sisters with central precocious puberty: Two case reports

Jiang LQ, Zhou YQ, Yuan K, Zhu JF, Fang YL, Wang CL

Primary mucosal-associated lymphoid tissue extranodal marginal zone lymphoma of the bladder from an 10024

imaging perspective: A case report

Jiang ZZ, Zheng YY, Hou CL, Liu XT

10033 Focal intramural hematoma as a potential pitfall for iatrogenic aortic dissection during subclavian artery

stenting: A case report

Zhang Y, Wang JW, Jin G, Liang B, Li X, Yang YT, Zhan QL

10040 Ventricular tachycardia originating from the His bundle: A case report

Zhang LY, Dong SJ, Yu HJ, Chu YJ

10046 Posthepatectomy jaundice induced by paroxysmal nocturnal hemoglobinuria: A case report

Liang HY, Xie XD, Jing GX, Wang M, Yu Y, Cui JF

ΙX

Contents

Thrice Monthly Volume 9 Number 32 November 16, 2021

ABOUT COVER

Editorial Board Member of World Journal of Clinical Cases, Jalaj Garg, FACC, MD, Academic Research, Assistant Professor, Division of Cardiology, Medical College of Wisconsin, Milwaukee, WI 53226, United States. garg.jalaj@yahoo.com

AIMS AND SCOPE

The primary aim of World Journal of Clinical Cases (WJCC, World J Clin Cases) is to provide scholars and readers from various fields of clinical medicine with a platform to publish high-quality clinical research articles and communicate their research findings online.

WJCC mainly publishes articles reporting research results and findings obtained in the field of clinical medicine and covering a wide range of topics, including case control studies, retrospective cohort studies, retrospective studies, clinical trials studies, observational studies, prospective studies, randomized controlled trials, randomized clinical trials, systematic reviews, meta-analysis, and case reports.

INDEXING/ABSTRACTING

The WJCC is now indexed in Science Citation Index Expanded (also known as SciSearch®), Journal Citation Reports/Science Edition, Scopus, PubMed, and PubMed Central. The 2021 Edition of Journal Citation Reports® cites the 2020 impact factor (IF) for WJCC as 1.337; IF without journal self cites: 1.301; 5-year IF: 1.742; Journal Citation Indicator: 0.33; Ranking: 119 among 169 journals in medicine, general and internal; and Quartile category: Q3. The WJCC's CiteScore for 2020 is 0.8 and Scopus CiteScore rank 2020: General Medicine is 493/793.

RESPONSIBLE EDITORS FOR THIS ISSUE

Production Editor: Jia-Hui Li; Production Department Director: Yu-Jie Ma; Editorial Office Director: Jin-Lei Wang.

NAME OF JOURNAL

World Journal of Clinical Cases

ISSN

ISSN 2307-8960 (online)

LAUNCH DATE

April 16, 2013

FREOUENCY

Thrice Monthly

EDITORS-IN-CHIEF

Dennis A Bloomfield, Sandro Vento, Bao-Gan Peng

EDITORIAL BOARD MEMBERS

https://www.wignet.com/2307-8960/editorialboard.htm

PUBLICATION DATE

November 16, 2021

COPYRIGHT

© 2021 Baishideng Publishing Group Inc

INSTRUCTIONS TO AUTHORS

https://www.wjgnet.com/bpg/gerinfo/204

GUIDELINES FOR ETHICS DOCUMENTS

https://www.wjgnet.com/bpg/GerInfo/287

GUIDELINES FOR NON-NATIVE SPEAKERS OF ENGLISH

https://www.wjgnet.com/bpg/gerinfo/240

PUBLICATION ETHICS

https://www.wjgnet.com/bpg/GerInfo/288

PUBLICATION MISCONDUCT

https://www.wjgnet.com/bpg/gerinfo/208

ARTICLE PROCESSING CHARGE

https://www.wjgnet.com/bpg/gerinfo/242

STEPS FOR SUBMITTING MANUSCRIPTS

https://www.wjgnet.com/bpg/GerInfo/239

ONLINE SUBMISSION

https://www.f6publishing.com

© 2021 Baishideng Publishing Group Inc. All rights reserved. 7041 Koll Center Parkway, Suite 160, Pleasanton, CA 94566, USA E-mail: bpgoffice@wjgnet.com https://www.wjgnet.com



Submit a Manuscript: https://www.f6publishing.com

World J Clin Cases 2021 November 16; 9(32): 9722-9730

DOI: 10.12998/wjcc.v9.i32.9722 ISSN 2307-8960 (online)

ORIGINAL ARTICLE

Case Control Study

Botulinum toxin associated with fissurectomy and anoplasty for hypertonic chronic anal fissure: A case-control study

Beatrice D'Orazio, Girolamo Geraci, Fausto Famà, Gloria Terranova, Gaetano Di Vita

ORCID number: Beatrice D'Orazio 0000-0002-3303-2469; Girolamo Geraci 0000-0002-8239-9830; Fausto Famà 0000-0002-9017-1991; Gloria Terranova 0000-0001-8190-0585; Gaetano Di Vita 0000-0003-2835-32.73.

Author contributions: D'Orazio B, Geraci G and Di Vita G conceived, devised and designed the manuscript; Terranova G collected the cases and iconography; D'Orazio B and Geraci G wrote the manuscript and participated in the sequence alignment; Di Vita G and Famà F revised and approved the final manuscript and its conclusions; All authors contributed to the study.

Institutional review board

statement: All procedures performed in studies involving human participants were in accordance with the ethical standards of the 1964 Helsinki Declaration and its later amendments or comparable ethical standards. The protocol for this study was submitted to the Ethical Committee of our institution "Ethical Committee Palermo 1-AUOP P. Giaccone" on March 1, 2018, which did not consider it necessary to approve it and waved, in that occasion, the requirement for ethical approval.

Beatrice D'Orazio, Girolamo Geraci, Gaetano Di Vita, Department of Surgical, Oncological and Stomatological Sciences, University of Palermo, Palermo 90100, Sicily, Italy

Fausto Famà, Department of Human Pathology in Adulthood and Childhood "G. Barresi", University Hospital of Messina, Messina 98121, Sicily, Italy

Gloria Terranova, Department of Surgical, Oncological and Stomatological Sciences, Postgraduate Medical School in General Surgery, University of Palermo, Palermo 90100, Sicily, Italy

Corresponding author: Gaetano Di Vita, MD, Chief Doctor, Professor, Surgeon, Department of Surgical, Oncological and Stomatological Sciences, University of Palermo, U.O. di Chirurgia Generale, Endoscopica, Diagnostica ed Interventistica, Palermo 90100, Sicily, Italy. divitagaetano@libero.it

Abstract

BACKGROUND

Lateral internal sphincterotomy is still the approach of choice for the treatment of chronic anal fissure (CAF) with internal anal sphincter (IAS) hypertonia, but it is burdened by high-risk postoperative faecal incontinence (FI). Sphincter saving procedures have recently been reconsidered as treatments to overcome this risk. The most employed procedure is fissurectomy with anoplasty, eventually associated with pharmacological sphincterotomy.

AIM

To evaluate whether fissurectomy and anoplasty with botulinum toxin injection improves the results of fissurectomy and anoplasty alone.

METHODS

We conducted a case-control study involving 30 male patients affected by CAF with hypertonic IAS who underwent fissurectomy and anoplasty with V-Y cutaneous flap advancement. The patients were divided into two groups: Those in group I underwent surgery alone, and those in group II underwent surgery and a botulinum toxin injection directly into the IAS. They were followed up for at least 2 years. The goals were to achieve complete healing of the patient and to assess the FI and recurrence rate along with manometry parameters.

RESULTS



Informed consent statement:

Informed written consent was obtained from all individual participants included in this study.

Conflict-of-interest statement: The authors report no conflicts of interest in this work. The authors declare that they have no competing interests. This article has not been presented or published elsewhere, and no financial support has been obtained for its preparation.

Data sharing statement: The datasets generated and/or analysed during the current study are available from the corresponding author upon reasonable request.

STROBE statement: The authors have read the STROBE Statement - checklist of items, and the manuscript was prepared and revised according to the STROBE Statement - checklist of items.

Country/Territory of origin: Italy

Specialty type: Surgery

Peer-review report's scientific quality classification

Grade A (Excellent): 0 Grade B (Very good): 0 Grade C (Good): C Grade D (Fair): 0 Grade E (Poor): 0

Open-Access: This article is an open-access article that was selected by an in-house editor and fully peer-reviewed by external reviewers. It is distributed in accordance with the Creative Commons Attribution NonCommercial (CC BY-NC 4.0) license, which permits others to distribute, remix, adapt, build upon this work non-commercially, and license their derivative works on different terms, provided the original work is properly cited and the use is non-commercial. See: htt p://creativecommons.org/License s/by-nc/4.0/

Received: February 16, 2021 Peer-review started: February 16,

The intensity and duration of post-defecatory pain decreased significantly in both groups of patients starting with the first defecation, and this reduction was higher in group II. Forty days after surgery, we achieved complete wound healing in all the patients in group II but only in 80% of the patients in group I (P < 0.032). We recorded 2 cases of recurrence, one in each group, and both healed with conservative therapy. We recorded one temporary and low-grade postoperative case of " de novo" FI. Manometry parameters reverted to the normal range earlier for group II patients.

CONCLUSION

The injection of botulinum toxin A in association with fissurectomy and anoplasty with a V-Y advancement flap improves the results of surgery alone in patients affected by CAF with IAS hypertonia.

Key Words: Proctology; Fissurectomy; Anoplasty; Anal fissure; Botulinum toxin

©The Author(s) 2021. Published by Baishideng Publishing Group Inc. All rights reserved.

Core Tip: Surgical sphincterotomy is still the approach of choice for the treatment of chronic anal fissure with internal anal sphincter hypertonia, even if it is burdened by a high risk of postoperative faecal incontinence. For this reason, sphincter-saving surgical procedures have recently been reconsidered to overcome this risk. In our work, we consider fissurectomy with anoplasty, and we wonder if the association with pharmacological sphincterotomy with botulinum toxin A injection may improve the outcomes in patients affected by chronic anal fissure with hypertonic internal anal sphincter. Therefore, this study aims to evaluate the results of the associated procedures in terms of reduction of faecal incontinence risk and recurrence rate and improvement of overall results in comparison with conventional sphincterotomy.

Citation: D'Orazio B, Geraci G, Famà F, Terranova G, Di Vita G. Botulinum toxin associated with fissurectomy and anoplasty for hypertonic chronic anal fissure: A case-control study. World J Clin Cases 2021; 9(32): 9722-9730

URL: https://www.wjgnet.com/2307-8960/full/v9/i32/9722.htm

DOI: https://dx.doi.org/10.12998/wjcc.v9.i32.9722

INTRODUCTION

Chronic anal fissures (CAFs), which are refractory to dietary, hygienic, and pharmacological therapy, require a surgical approach. A hypertonic internal anal sphincter (IAS) is associated with 40%-60% of CAFs[1-4]. To date, the role and genesis of the augmented IAS tone remains unknown; in fact, we wondered whether it is a cause or a consequence of CAF. During the last few decades, the treatment of this disease aimed to reduce IAS tone with medical and surgical approaches, and lateral internal sphincterotomy (LIS) currently represents the preferred approach.

This latter stands apart for its low rate of postoperative complications as well as its high rate of success, which reaches approximately 95%; furthermore, it allows a fast resolution of clinical symptoms since the first postoperative defecation, leading to complete healing within approximately 4-6 wk. Nevertheless, the greatest disadvantage of the abovementioned procedure is the high rate of faecal incontinence (FI) occurrence, which accounts for 30%-40% of cases. A meta-analysis from 2013 evaluated the long-term incidence of FI after LIS and showed an overall continence alteration risk of 14%[5].

Sphincter-saving procedures have been recently reconsidered as a valuable alternative to reduce the risk of FI in both children and adults[6]. Among the latter, fissurectomy and anoplasty with a V-Y advancement flap have been employed by our team for a few years, with outstanding results[1,7].

The aim of our study was to examine whether fissurectomy and anoplasty with botulinum toxin A (BT) injection improves the results of surgery alone in patients affected by CAF with IAS hypertonia. Therefore, we conducted a case-control study

WJCC | https://www.wjgnet.com

First decision: May 4, 2021 Revised: May 7, 2021 Accepted: August 25, 2021 Article in press: August 25, 2021 Published online: November 16,

P-Reviewer: Tsimogiannis K

S-Editor: Yan JP L-Editor: Filipodia P-Editor: Li JH



between two groups of patients who underwent fissurectomy and anoplasty with or without BT injection.

MATERIALS AND METHODS

This case-control study involved 30 male patients, all affected by idiopathic and nonrecurrent CAFs with hypertonic IAS. Fifteen underwent fissurectomy and anoplasty from April 2018 until January 2019 (group I), and 15 underwent fissurectomy and anoplasty with BT injection from 2011 until 2015 (group II). The two groups were matched for demographic and clinical data (Table 1).

The exclusion criteria for the study were the presence of multiple fissures, fistulas in ano, syphilis, inflammatory bowel disease, anal abscess, malignant disease, and previous proctology surgery. All patients were followed up for at least 2 years after the surgical procedure. The patients' outcome data were retrieved from a prospectively monitored database.

We conducted this study in compliance with the principles of the Declaration of Helsinki. The protocol for this study was submitted to the Ethical Committee of our institution, which did not consider it necessary to approve. Written informed consent was obtained from all study participants.

Preoperative manometric evaluation was performed after a reasonable period of suspension of all medical therapies influencing IAS tone, and it was carried out by a manometric sensor using station pull-through as described in our previous work[7]. Then, we performed postoperative manometric evaluations at 12 and 24 mo.

Data collected on healthy subjects by our anorectal pathophysiological laboratory showed that normal values of maximum resting pressure (MRP) and maximum squeeze pressure (MSP) were 68.1 ± 12.3 mmHg and 112 ± 36.2 mmHg, respectively [7]. Ultraslow wave activity (USWA) was detected in only 10% of healthy patients. The normal range of MRP, according to Jones et al[8], was 45-85 mmHg; therefore, CAF without hypertonic IAS was defined as those with MRP values < 85 mmHg.

All patients underwent fissurectomy and anoplasty with V-Y skin flap advancement lying in a gynaecological position under spinal or general anaesthesia.

The sentinel skin tags, and hypertrophied anal papilla located at the dentate line were excised, if present; the tissue at the base of the fissure was curetted until clean IAS muscle fibres were reached. Technical details concerning the surgical procedure have already been widely explained in a previous work from our group [9,10].

Once fissurectomy was performed, patients in group II underwent a local injection of 30 UI of BT (Botox, Allergan Westport, Ireland)[11] directly into the IAS. Each patient received a total of 30 UI of BT: 15 UI injected at 3 h in gynaecological position and 15 UI injected at 9 h. None of the patients were taking concomitant oral medication that could interfere with the action of BT (e.g., aminoglycoside, baclofen, dantrolene, diazepam), and we did not register any case of hypersensitivity to any component of BT. Metronidazole was administered intravenously at a dose of 500 mg 1 h before surgery; subsequently, it was administered *per os* at a dosage of 250 mg three times a day for 7 d. During the first 2 weeks after the surgery, the patients took variable doses of psyllium fibres. A laxative preparation (sennosides) was administered orally to patients who had not yet passed stools for 3 d after surgery. All patients received 100 mg of diclofenac intramuscularly immediately after surgery, and they were instructed to take only 100 mg of nimesulide tablets at home if needed.

Complete healing was defined as complete epithelialization of the advancement skin flap. Recurrent CAFs were defined as those that occurred after the complete healing of the previous wound. Both the duration and intensity of post-defecatory pain were evaluated; the intensity was evaluated with a visual analogue scale.

FI was assessed preoperatively and 6, 12 and 24 months after surgery according to Pescatori's grading system[12]: A incontinence for flatus and mucus; B for liquid stool; C for solid stool; 1 for occasional; 2 for weekly; and 3 for daily. Patients were discharged within 24 h after surgery; afterwards, they were examined until they healed completely, and they were also followed up until 24 months after the surgical procedure. Regardless of the scheduled appointments, patients were seen on request.

Statistical analysis

Continuous variables were expressed as the mean ± SD, qualitative data as absolute frequencies, and MRP values were also given as the median and range. Student's t-test with Welch correction was used to analyse the differences in pain score and pain duration at each registration point. Values of P < 0.05 were considered statistically

53.3

NS

NS

Table 1 Demographic data and clinical features of chronic anal fissure							
	Group I		Group II		P value		
	n	%	n	%			
Age in yr ¹	35.2 ± 10.8		29.9 ± 13.9		NS		
Hypertrophied anal papilla	11	73.3	12	80	NS		
Skin tags	9	60	8	53.3	NS		
Symptoms							
Pain	15	100	15	100	NS		
Bleeding	10	66.6	9	60	NS		

53.3

Pruritus

Duration of symptoms in mo

significant.

RESULTS

This study included 30 men. At the time of the surgical procedure, the median age of the patients was 35 years in group I and 29 years in group II (range 18-61). We did not report any significant differences between the two groups of patients regarding bowel function, preoperative FI, intensity and duration of post-defecation pain, IAS tone or USWA detection. Demographic data of the patients in the study and clinical features of CAFs are reported in Table 1.

 20.8 ± 12.9

Healing fissure and relief of symptoms

 19 ± 133.5

We achieved complete wound healing within 40 d for all patients in group II and for 80% of those in group I (P < 0.032). All patients in group I reached complete healing within 50 d.

The intensity and duration of post-defecatory pain were significantly reduced in comparison to the preoperative values starting with the first postoperative defecation in both groups; they were greatly reduced in group II patients (P < 0.0001) (Figure 1), while we observed less reduction in both the intensity (P < 0.0095) and duration (P < 0.0095) 0.014 in group I) of pain in group I patients (Figure 2).

None of the patients complained about itching, bleeding, or pain 40 d after surgery. Analgesic consumption decreased significantly after the first defecation.

We recorded 2 cases of preoperative FI, one in each group of patients and both of grade A1 according to Pescatori's grading system[12]. In group II, FI worsened 1 month after surgery, while at 3 months after the procedure, its grading was similar to that of the preoperative FI. We observed only 1 case of postoperative "de novo" FI in group II, which was temporary and of grade A1.

Recurrence

We observed only 2 cases of recurrence, one in each group of patients. The site of recurrence was different from the primary location; both occurred within 2 years of surgery and were characterized by the persistence of IAS hypertonia. Both patients underwent medical treatment consisting of implementation of fibre in the diet, employment of local products containing nifedipine or lidocaine and anal dilators. The patients responded to conservative therapy with complete healing.

Manometry findings

Preoperative values of MRP were significantly higher than those of healthy subjects in both groups of patients (P < 0.001), while MSP values were only slightly increased (P =NS).

¹Values expressed as mean ± SD. NS: No statistically significant differences.

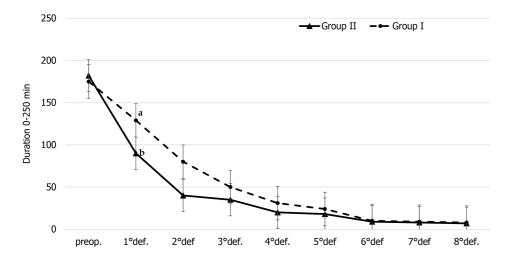

Figure 1 Duration of post-defecatory pain preoperatively and after fissurectomy and anoplasty with V-Y advancement flap alone (group I) and associated with botulinum toxin A injection in the internal anal sphincter (group II). Significant difference vs preoperative values: ^aP < 0.014: ^bP < 0.0001.

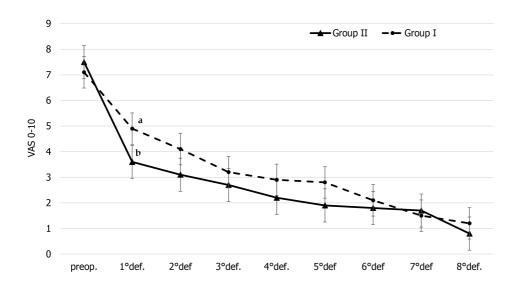

Figure 2 Intensity of post-defecatory pain preoperatively and after fissurectomy and anoplasty with V-Y advancement flap alone (group I) and associated with botulinum toxin A injection in the internal anal sphincter (group II). Significant difference vs preoperative values: ^aP < 0.0095; ^b P < 0.0001.

In both groups of patients, MSP values at 12 and 24 mo after surgery did not significantly differ from the preoperative values or those of healthy subjects. In group I patients, MRP values at 12 mo after surgery were significantly lower than the preoperative values (P < 0.02), while they were still increased compared with healthy subjects (P < 0.005). At 24 months after surgery, MRP values were similar to those of healthy subjects (P = NS).

In group II patients, MRP values at 12 months after surgery were significantly lower than the preoperative values (P < 0.001), while they were still increased compared to healthy subjects (P < 0.01). At 24 months after surgery, MRP values were similar to those of healthy subjects (P = NS). Preoperative detection of USWA in both groups was significantly higher than that in healthy subjects (P < 0.001). This value decreased significantly after 12 months and was within the normal range after 24 months.

Complications and follow-up

There were no cases of urinary retention, anal stenosis or keyhole deformity. No necrosis of the transposed flap was reported. We did not observe any local complications related to the injection of the BT. The few postoperative complications recorded were of slight severity and in no case required further surgery; in particular, two infections were detected in the donor site, and a partial breakdown of the flap occurred in 1 case.

DISCUSSION

This study shows that the association of BT injection with fissurectomy and anoplasty improves the results compared with the surgery procedure alone. In fact, we observed a faster and greater reduction in both the intensity and duration of post-defecatory pain as well as a quicker healing of wounds and normalization of IAS tone in patients treated with BT injection. Regarding FI occurrence, we recorded a worsening of preoperative cases and 1 "de novo" postoperative case in group II.

The role of hypertonic IAS in the pathogenesis of this disease is still unclear. Various studies, both in vivo and with corpses[13,14], demonstrate that small arterial branches arising from the rectal artery pass through the IAS to ensure blood supply to the transition zone so that a hypertonic IAS might worsen the blood perfusion and prevent the healing process, leading to the genesis of CAF. However, hypertonic IAS is present only in 40%-60% [1-4] of CAFs, and as some research has indicated, the healing process takes place regardless of the IAS pressure. Pascual et al[3] showed that there were no significant differences concerning anal pressure, assessed with manometry or endoanal ultrasound, between healed and non-healed CAFs. Furthermore, surgical procedures, such as fissurectomy and anoplasty with flap advancement, lead to the resolution of CAF without interfering with the IAS tone, and even years after the procedure, we might record a normalization of IAS tone concurrently with CAF healing[15].

Considering the above findings, LIS should be reconsidered given the high incidence of FI resulting from the entity of the IAS section and, above all, considering that FI worsens naturally with ageing.

Fissurectomy is the most employed procedure to preserve the structural and functional integrity of the IAS. The fissurectomy itself produces wound debridement and removes the brady-trophic scar tissue, from which fresh wound edges and an acute fissure arise. This surgical procedure has been performed alone[16-18] or in association with pharmacological sphincterotomy to improve its outcome[19-25] and reduce its complications. After surgical fissurectomy, which may or may not be followed by chemical sphincterotomy, we observed complete second intention healing even after 10 weeks, with a rate of failure up to 34%. The rate of recurrence and healing failure of fissurectomy might be a consequence of the naked ischaemic area left at the wound site; therefore, the use of a flap to cover up this area is designed to relocate healthy and blood-supplied tissue coming from different arterial districts 26-36]. Another advantage of using a flap may be represented by the boosting effect on cutaneous circumference of the anal canal, which reduces the risk of splitting. Lastly, the employment of drugs enables the reduction of IAS tone and leads to an improvement in the blood supply of the naked area[37-39].

CONCLUSION

This study shows that the association of BT injection with a sphincter-saving procedure enables a temporary reduction of the IAS tone, improving the outcomes.

ARTICLE HIGHLIGHTS

Research background

Lateral internal sphincterotomy is still the approach of choice for the treatment of chronic anal fissure (CAF) with internal anal sphincter (IAS) hypertonia, but it is burdened by high-risk postoperative faecal incontinence.

Research motivation

Sphincter-saving procedures have been recently reconsidered as treatments to overcome this risk.

Research objectives

The aim of our study was to evaluate whether fissurectomy and anoplasty with

botulinum toxin injection improves the results of fissurectomy and anoplasty alone.

Research methods

We conducted a case-control study involving 30 male patients affected by CAF with hypertonic IAS who underwent fissurectomy and anoplasty with V-Y cutaneous flap advancement. The patients were divided into two groups: Those in group I underwent surgery alone, and those in group II underwent surgery and a botulinum toxin injection directly into the IAS. They were followed up for at least 2 years.

Research results

The intensity and duration of post-defecatory pain decreased significantly in both groups of patients starting with the first defecation, and this reduction was higher in group II. Forty days after surgery, we achieved complete wound healing in all the patients in group II but only in 80% of the patients in group I (P < 0.032). We recorded 2 cases of recurrence, one in each group, and both healed with conservative therapy. We recorded one temporary and low-grade postoperative case of "de novo" faecal incontinence. Manometry parameters reverted earlier to the normal range in group II patients.

Research conclusions

The injection of botulinum toxin A in association with fissurectomy and anoplasty with a V-Y advancement flap improves the results of surgery alone in patients affected by CAF with IAS hypertonia.

Research perspectives

Further studies with larger samples of patients are necessary to ensure a greater foundation for our findings. The outcomes of this study might be considered a starting point to consider the sphincter-saving procedure, eventually associated with pharmacological sphincterotomy, as the treatment of choice for all patients affected by chronic anal fissure regardless of the internal anal sphincter tone.

ACKNOWLEDGEMENTS

We thank Prof. Piero Luigi Almasio from the University of Palermo (Promise Department) for his valuable contribution to the statistical analysis of this work.

REFERENCES

- Patti R, Famà F, Barrera T, Migliore G, Di Vita G. Fissurectomy and anal advancement flap for anterior chronic anal fissure without hypertonia of the internal anal sphincter in females. Colorectal *Dis* 2010; **12**: 1127-1130 [PMID: 19843117 DOI: 10.1111/j.1463-1318.2009.02068.x]
- Bove A, Balzano A, Perrotti P, Antropoli C, Lombardi G, Pucciani F. Different anal pressure profiles in patients with anal fissure. Tech Coloproctol 2004; 8: 151-6; discussion 156 [PMID: 15654521 DOI: 10.1007/s10151-004-0079-z
- Pascual M, Pera M, Courtier R, Gil MJ, Parés D, Puig S, Andreu M, Grande L. Endosonographic and manometric evaluation of internal anal sphincter in patients with chronic anal fissure and its correlation with clinical outcome after topical glyceryl trinitrate therapy. Int J Colorectal Dis 2007; 22: 963-967 [PMID: 17216217 DOI: 10.1007/s00384-006-0251-1]
- Anaraki F, Foroughifar T, Laleh Hossein S, Etemad O. Evaluation of outcomes in fissurectomy and V-Y advancement flap for the treatment of chronic anal fissure. JCOL 2018; 38: 132-136 [DOI: 10.1016/j.jcol.2018.02.001]
- 5 Garg P, Garg M, Menon GR. Long-term continence disturbance after lateral internal sphincterotomy for chronic anal fissure: a systematic review and meta-analysis. Colorectal Dis 2013; 15: e104-e117 [PMID: 23320551 DOI: 10.1111/codi.12108]
- 6 Aigner F, Conrad F. Fissurectomy for treatment of chronic anal fissures. Dis Colon Rectum 2008; 51: 1163; author reply 1164 [PMID: 18454293 DOI: 10.1007/s10350-008-9273-9]
- 7 Patti R, Territo V, Aiello P, Angelo GL, Di Vita G. Manometric evaluation of internal anal sphincter after fissurectomy and anoplasty for chronic anal fissure: a prospective study. Am Surg 2012; 78: 523-527 [PMID: 22546122]
- 8 Jones OM, Ramalingam T, Lindsey I, Cunningham C, George BD, Mortensen NJ. Digital rectal examination of sphincter pressures in chronic anal fissure is unreliable. Dis Colon Rectum 2005; 48: 349-352 [PMID: 15812586 DOI: 10.1007/s10350-004-0753-2]
- D'Orazio B, Geraci G, Famà F, Cudia B, Martorana G, Sciumé C, Corbo G, Terranova G, Bonventre



- S, Di Vita G. Long term outcomes of fissurectomy and anoplasty for chronic anterior anal fissure without hypertonia: low recurrences and continence conservation. Ann Ital Chir 2020; 9 [PMID: 337643291
- 10 D'Orazio B, Geraci G, Sciumé C, Cudia B, Di Vita G. Surgical sphincter saving approach for chronic anal fissure without internal anal sphincter hypertonia: is it effective? Policlinico Sez. Med 2020; 127: 1-00 [DOI: 10.7353/polmed.2020.127.001]
- D'Orazio B, Geraci G, Martorana G, Sciumé C, Corbo G, Di Vita G. Fisurectomy and anoplasty with botulinum toxin injection in patients with chronic anal posterior fissure with hypertonia: a long-term evaluation. Updates Surg 2020; 73: 1575-1581 [PMID: 32666478 DOI: 10.1007/s13304-020-00846-y
- 12 **Pescatori M**, Anastasio G, Bottini C, Mentasti A. New grading and scoring for anal incontinence. Evaluation of 335 patients. Dis Colon Rectum 1992; 35: 482-487 [PMID: 1568401 DOI: 10.1007/BF02049407]
- Klosterhalfen B, Vogel P, Rixen H, Mittermayer C. Topography of the inferior rectal artery: a possible cause of chronic, primary anal fissure. Dis Colon Rectum 1989; 32: 43-52 [PMID: 2910660] DOI: 10.1007/BF025547251
- Schouten WR, Briel JW, Auwerda JJ. Relationship between anal pressure and anodermal blood flow. The vascular pathogenesis of anal fissures. Dis Colon Rectum 1994; 37: 664-669 [PMID: 8026232 DOI: 10.1007/BF02054409]
- 15 Patti R, Guercio G, Territo V, Aiello P, Angelo GL, Di Vita G. Advancement flap in the management of chronic anal fissure: a prospective study. Updates Surg 2012; 64: 101-106 [PMID: 22488270 DOI: 10.1007/s13304-012-0147-2]
- Schornagel IL, Witvliet M, Engel AF. Five-year results of fissurectomy for chronic anal fissure: low recurrence rate and minimal effect on continence. Colorectal Dis 2012; 14: 997-1000 [PMID: 21955514 DOI: 10.1111/j.1463-1318.2011.02840.x]
- Zeitoun JD, Blanchard P, Fathallah N, Benfredj P, Lemarchand N, de Parades V. Long-term Outcome of a Fissurectomy: A Prospective Single-Arm Study of 50 Operations out of 349 Initial Patients. Ann Coloproctol 2018; 34: 83-87 [PMID: 29742858 DOI: 10.3393/ac.2017.06.12]
- Sileri P, Stolfi VM, Franceschilli L, Grande M, Di Giorgio A, D'Ugo S, Attina' G, D'Eletto M, Gaspari AL. Conservative and surgical treatment of chronic anal fissure: prospective longer term results. J Gastrointest Surg 2010; 14: 773-780 [PMID: 20195915 DOI: 10.1007/s11605-010-1154-6]
- Witte ME, Klaase JM, Koop R. Fissurectomy combined with botulinum toxin A injection for medically resistant chronic anal fissures. Colorectal Dis 2010; 12: e163-e169 [PMID: 19832866 DOI: 10.1111/j.1463-1318.2009.02063.x]
- Baraza W, Boereboom C, Shorthouse A, Brown S. The long-term efficacy of fissurectomy and botulinum toxin injection for chronic anal fissure in females. Dis Colon Rectum 2008; 51: 239-243 [PMID: 18175186 DOI: 10.1007/s10350-007-9161-8]
- Scholz T, Hetzer FH, Dindo D, Demartines N, Clavien PA, Hahnloser D. Long-term follow-up after combined fissurectomy and Botox injection for chronic anal fissures. Int J Colorectal Dis 2007; 22: 1077-1081 [PMID: 17262202 DOI: 10.1007/s00384-006-0261-z]
- Arthur JD, Makin CA, El-Sayed TY, Walsh CJ. A pilot comparative study of fissurectomy/diltiazem and fissurectomy/botulinum toxin in the treatment of chronic anal fissure. Tech Coloproctol 2008; 12: 331-6; discussion 336 [PMID: 19018466 DOI: 10.1007/s10151-008-0444-4]
- Engel AF, Eijsbouts QA, Balk AG. Fissurectomy and isosorbide dinitrate for chronic fissure in ano not responding to conservative treatment. Br J Surg 2002; 89: 79-83 [PMID: 11851668 DOI: 10.1046/j.0007-1323.2001.01958.x
- Andicoechea Agorría A, Del Casar Lizcano JM, Barbón Remis E, Jara Quezada JH, Fernández Fernández JC, Sánchez Sánchez MDR, Quintela Baizán I, Vivoso Piñero F. Treatment of a chronic anal fissure with a botulin toxin A injection and fissurectomy. Rev Esp Enferm Dig 2019; 111: 672-676 [PMID: 31333035 DOI: 10.17235/reed.2019.6202/2019]
- Giordano P, Gravante G, Grondona P, Ruggiero B, Porrett T, Lunniss PJ. Simple cutaneous advancement flap anoplasty for resistant chronic anal fissure: a prospective study. World J Surg 2009; 33: 1058-1063 [PMID: 19225835 DOI: 10.1007/s00268-009-9937-1]
- Samson RB, Stewart WR. Sliding skin grafts in the treatment of anal fissures. Dis Colon Rectum 1970; **13**: 372-375 [PMID: 4919565 DOI: 10.1007/BF02616758]
- Owen HA, Edwards DP, Khosraviani K, Phillips RK. The house advancement anoplasty for treatment of anal disorders. J R Army Med Corps 2006; **152**: 87-88 [PMID: 17175769 DOI: 10.1136/jramc-152-02-02]
- Kenefick NJ, Gee AS, Durdey P. Treatment of resistant anal fissure with advancement anoplasty. Colorectal Dis 2002; 4: 463-466 [PMID: 12790921 DOI: 10.1046/j.1463-1318.2002.00373.x]
- Nyam DC, Wilson RG, Stewart KJ, Farouk R, Bartolo DC. Island advancement flaps in the management of anal fissures. Br J Surg 1995; 82: 326-328 [PMID: 7795999 DOI: 10.1002/bjs.1800820315]
- Singh M, Sharma A, Gardiner A, Duthie GS. Early results of a rotational flap to treat chronic anal fissures. Int J Colorectal Dis 2005; 20: 339-342 [PMID: 15959791 DOI: 10.1007/s00384-004-0663-81
- Patel SD, Oxenham T, Praveen BV. Medium-term results of anal advancement flap compared with lateral sphincterotomy for the treatment of anal fissure. Int J Colorectal Dis 2011; 26: 1211-1214 [PMID: 21562745 DOI: 10.1007/s00384-011-1234-4]



- 32 Hancke E, Suchan K, Völke K. Anokutaner Advancement-Flap zur sphinkterchonenden chirurgischen Therapie der chronischen Analfissur. Coloproctology 2020; 42: 270-276 [DOI: 10.1007/s00053-020-00449-6]
- Abramowitz L, Bouchard D, Souffran M, Devulder F, Ganansia R, Castinel A, Suduca JM, Soudan D, Varastet M, Staumont G; GREP: Groupe de Recherche En Proctologie de la Société Nationale Française de Colo-Proctologie; CREGG: Club de Réflexion des cabinets et Groupe d'Hépato-Gastroentérologie. Sphincter-sparing anal-fissure surgery: a 1-year prospective, observational, multicentre study of fissurectomy with anoplasty. Colorectal Dis 2013; 15: 359-367 [PMID: 22776322 DOI: 10.1111/j.1463-1318.2012.03176.x]
- Chambers W, Sajal R, Dixon A. V-Y advancement flap as first-line treatment for all chronic anal fissures. Int J Colorectal Dis 2010; 25: 645-648 [PMID: 20177691 DOI: 10.1007/s00384-010-0881-1]
- Sobrado Júnior CW, Hora JAB, Sobrado LF, Guzela VR, Nahas SC, Cecconello I. Anoplasty with skin tag flap for the treatment of chronic anal fissure. Rev Col Bras Cir 2019; 46: e20192181 [PMID: 31432983 DOI: 10.1590/0100-6991e-20192181]
- Sahebally SM, Walsh SR, Mahmood W, Aherne TM, Joyce MR. Anal advancement flap vs lateral internal sphincterotomy for chronic anal fissure- a systematic review and meta-analysis. Int J Surg 2018; 49: 16-21 [PMID: 29233787 DOI: 10.1016/j.ijsu.2017.12.002]
- D'Orazio B, Sciumé C, Famà F, Bonventre S, Martorana G, Corbo G, Calí D, Terranova G, Vita GD, Geraci G. Surgical Sphincter Saving Approach and Topical Nifedipine for Chronic Anal Fissure with Hypertonic Internal Anal Sphincter. Chirurgia (Bucur) 2020; 115: 585-594 [PMID: 33138895 DOI: 10.21614/chirurgia.115.5.585]
- 38 Patti R, Famà F, Tornambè A, Asaro G, Di Vita G. Fissurectomy combined with anoplasty and injection of botulinum toxin in treatment of anterior chronic anal fissure with hypertonia of internal anal sphincter: a pilot study. Tech Coloproctol 2010; 14: 31-36 [PMID: 20127381 DOI: 10.1007/s10151-009-0562-7]
- Pinto-Lopes R, Thahir A, Halahakoon VC. An Analysis of the Decision-Making Process After "Decision not to Operate" in Acutely Unwell, High-Risk General Surgery Patients. Am J Hosp Palliat Care 2020; 37: 632-635 [PMID: 31814434 DOI: 10.1177/1049909119893598]



Published by Baishideng Publishing Group Inc

7041 Koll Center Parkway, Suite 160, Pleasanton, CA 94566, USA

Telephone: +1-925-3991568

E-mail: bpgoffice@wjgnet.com

Help Desk: https://www.f6publishing.com/helpdesk

https://www.wjgnet.com

