

# Long-lasting coma

**Sergio Bagnato, PhD, MD<sup>a</sup>**  
**Cristina Boccagni, MD<sup>a</sup>**  
**Antonino Sant'Angelo, PhD, MD<sup>a</sup>**  
**Alexander A. Fingelkurts, PhD<sup>b</sup>**  
**Andrew A. Fingelkurts, PhD<sup>b</sup>**  
**Cesare Gagliardo, PhD, MD<sup>c</sup>**  
**Giuseppe Galardi, MD<sup>a</sup>**

<sup>a</sup> Unit of Neurophysiology and Unit for Severe Acquired Brain Injuries, Rehabilitation Department, Foundation Institute San Raffaele - G. Giglio, Cefalù (PA), Italy

<sup>b</sup> BM-Science – Brain and Mind Technologies Research Center, Espoo, Finland.

<sup>c</sup> Department of Medical and Forensic Biopathology and Biotechnologies, Section of Radiological Sciences, University of Palermo, Italy

Correspondence to: Sergio Bagnato  
E-mail: sergiobagnato@gmail.com

## Summary

**In this report, we describe the case of a patient who has remained in a comatose state for more than one year after a traumatic and hypoxic brain injury. This state, which we refer to as long-lasting coma (LLC), may be a disorder of consciousness with significantly different features from those of conventional coma, the vegetative state, or brain death. On the basis of clinical, neurophysiological and neuroimaging data, we hypothesize that a multilevel involvement of the ascending reticular activating system is required in LLC. This description may be useful for the identification of other patients suffering from this severe disorder of consciousness, which raises important ethical issues.**

*KEY WORDS: ascending reticular activating system (ARAS), coma diagnosis, coma pathophysiology, coma prognosis, disorders of consciousness, vegetative state.*

## Introduction

Coma is usually a transient state that occurs as a result of a severe brain injury (Young, 2009).

Generally, patients in a coma either progress to full recovery of consciousness or die. A third and much less common mode of progression is the transition into unresponsive wakefulness syndrome (UWS, formerly known as the vegetative state), a condition in which patients appear to be awake, but exhibit no signs of awareness of themselves or of their environment (Royal College of Physicians, 2003; Laureys et al., 2010). Instead, the persistence of a true comatose state four weeks after cerebral damage is considered to be very rare (Monti et al., 2010). Furthermore, in the past, the term “chronic coma” was applied to patients who would have been more accurately classified as having UWS (Guérit, 1994). As a consequence, the literature contains no clinical, neurophysiological or neuroimaging descriptions of patients in a long-lasting coma (LLC). In this report, we describe the case of a patient who was still in a comatose state 14 months after his initial brain injury. We hope that this report will prompt a discussion about both the pathophysiological and the ethical issues associated with this very rare clinical condition.

## Case description and neurophysiological and neuroimaging data

A 46-year-old man with a history of epilepsy had an automobile accident that resulted in brain and thoracic trauma with cardiorespiratory arrest. He received advanced life support, recovered cardiopulmonary functions approximately 30 minutes after initiation of resuscitation, and was subsequently admitted to the intensive care unit (ICU) in a comatose state [Glasgow Coma Scale (GCS) score of 3]. A computed tomography scan showed a right parietal lobe contusion, multiple facial and rib fractures, bilateral scapular fractures, and a fracture of the fourth lumbar vertebra. A brain magnetic resonance imaging (MRI) scan performed eight days after the injury revealed evidence of massive hypoxic damage associated with signs of traumatic brain injury (Fig. 1). After 41 days of hospitalization in the ICU, the patient was admitted to our Unit for Severe Acquired Brain Injuries (USABI), which specializes in the rehabilitation of patients with post-acute disorders of consciousness. Over the following thirteen months of the patient's stay at the USABI, he underwent daily neurological examinations performed by neurologists (CB,

AS) with expertise in the evaluation of patients with disorders of consciousness. They documented the persistence of a comatose state without evidence of transition into UWS, according to the current diagnostic criteria (Royal College of Physicians, 2003). Neurological examination fourteen months after the initial brain injury showed that the patient had a GCS score of 4, with no brainstem reflexes, no respiratory drive and a persistent need for respiratory support, and increased muscular tone and deep tendon reflexes. Brain death was ruled out by the ongoing presence of extensor posturing in the upper extremities after noxious stimulus presentation (Wijdicks et al., 2010). The patient's GCS score had been 3 until the third month after the brain injury, when it advanced to 4 (E1, V1, M2), after which

no further changes occurred. The patient was also evaluated weekly with the Coma Recovery Scale Revised (CRS-R) (Giacino et al., 2004), which is considered the most appropriate tool for the assessment of patients with disorders of consciousness (Seel et al., 2010). In the third month after the brain injury, the patient's CRS-R score increased from 0 (this had been his score since admission) to 1 when he exhibited abnormal posturing that changed his motor subscale score from 0 to 1. No further changes occurred thereafter. Monthly electroencephalographic (EEG) evaluations showed low amplitude (<20  $\mu$ V) background activity, which was not reactive to opening of the eyes or to presentation of auditory or painful stimuli, and some epileptiform activity (Fig. 2). A 24-hour EEG recording was devoid of electrophys-

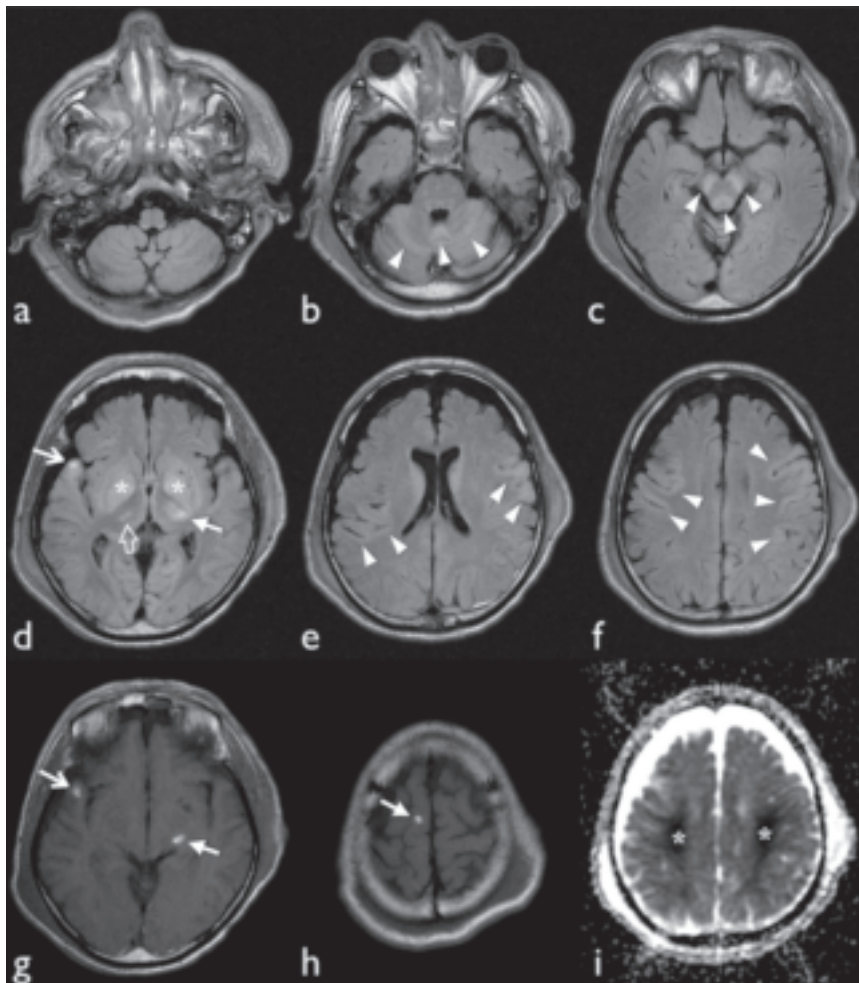

Figure 1 - Brain MRI performed 8 days after the acute event.

Axial T2-weighted fluid-attenuated inversion recovery (FLAIR-T2w) images of the medulla oblongata (a), pons (b), midbrain (c), basal ganglia (d), corona radiata (e) and centrum semiovale (f). Axial spin echo T1-weighted images of the diencephalon (g) and vertex (h). Axial apparent diffusion coefficient (ADC) map from a diffusion-weighted imaging sequence acquired with  $b = 1000\text{s/mm}^2$  (i). Predominant cerebral hypoperfusion signs: bilateral hyperintense edematous white matter tracts and gyri with compressed sulci in FLAIR-T2w image (arrow heads: b, c, e, f); hyperintense edematous globus pallidi in FLAIR-T2w image (asterisks: d) and deep white matter infarct within the watershed zone between anterior and middle cerebral artery territories showing restriction of diffusion in ADC maps (asterisks: i). The following signs of head trauma were evident: 1) a small hemorrhagic cerebral contusion involving the right superior temporal gyrus (long filled arrow in d) with evidence of T1 shortening caused by extracellular methemoglobin (late subacute hemorrhage; long filled arrow in g); 2) diffuse axonal injuries in the posterior arm of the left internal capsule (late subacute hemorrhagic lesions; short filled arrows in d and g) and at the vertex (h); 3) two small non-hemorrhagic shearing lesions in the right thalamus (empty arrow in d); 4) bilateral subdural frontotemporal hygromas that were difficult to recognize in FLAIR-T2w images but clear in the ADC map; 5) edema of splanchnocranium soft tissues with bleeding in the paranasal sinuses as an indirect sign of multiple fractures (a, b, c); and 6) extracranial subgaleal hematomas that were evident bilaterally (d, e, f, g, h, i).

iological signs of sleep-wake cycles. An advanced quantitative EEG analysis based on operational architectonics (Fingelkurts et al., 2012a,b) will be reported in a separate article. The evaluation of mismatch negativity, an event-related potential that, in the context of repetitive auditory stimulation, is automatically generated in the brain in response to a stimulus that deviates from the preceding stimulus, revealed no responses either to frequent or to deviant stimuli. Study of median nerve somatosensory evoked potentials showed no cortical or subcortical responses, while evaluation of brainstem auditory evoked potentials demonstrated a bilateral absence of all waves following the first one (i.e. of II, III, IV, and V waves). A blink reflex study confirmed brainstem involvement, showing bilateral absence of the R1 and R2 responses. Approximately four months after the brain injury, the patient underwent an <sup>18</sup>F-fluorodeoxyglucose positron emission tomography study (FDG PET) that revealed a severe and widespread

reduction of brain metabolism, except in the anterior regions of the frontal lobes (Fig. 3).

Written informed consent was obtained from the patient's legal guardian for all procedures, and the study was approved by the local ethics committee.

### Discussion

Coma is traditionally defined as a condition of unarousable unconsciousness due to dysfunction of the brain's ascending reticular activating system (ARAS), which is responsible for arousal and maintenance of wakefulness (Young, 2009). The ARAS is a complex and diffuse network of neurons projecting from multiple brainstem nuclei to the cortex, via thalamic and extrathalamic pathways. In particular, ARAS brainstem nuclei project to the intralaminar nuclei in the thalamus, which in turn have diffuse activating

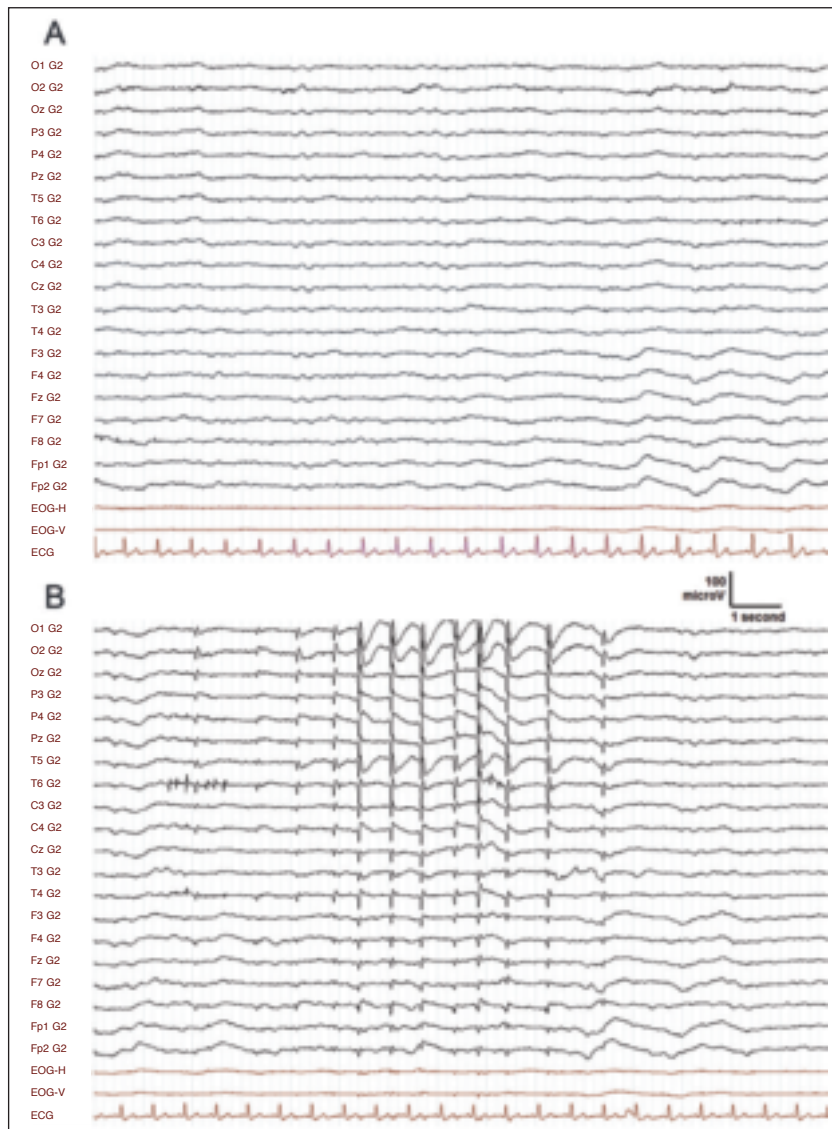

Figure 2 - EEG results. A. EEG revealing low amplitude (<20  $\mu$ V) background activity at 3-4 Hz (delta and theta bands). B. Epileptiform discharges with spikes and spike-waves associated with bilateral shoulder myoclonus. Intermittent epileptiform discharges and associated myoclonus were responsive to intravenous administration of benzodiazepines, without changes in the level of consciousness, suggesting that the epileptiform activity was not affecting the patient's consciousness. At the time of the EEG recording, the patient was medicated with 2000 mg of levetiracetam per day. Both A and B are from an EEG recorded approximately nine months after the brain injury. Spontaneous electrical brain activity was recorded from 20 electrodes (O<sub>1</sub>, O<sub>2</sub>, O<sub>2</sub>, P<sub>3</sub>, P<sub>4</sub>, P<sub>2</sub>, T<sub>5</sub>, T<sub>6</sub>, C<sub>3</sub>, C<sub>4</sub>, C<sub>2</sub>, T<sub>3</sub>, T<sub>4</sub>, F<sub>3</sub>, F<sub>4</sub>, F<sub>2</sub>, F<sub>7</sub>, F<sub>8</sub>, Fp<sub>1</sub>, Fp<sub>2</sub>) placed in accordance with the International 10-20 System (band-pass, 0.5-70 Hz; sampling rate, 200 Hz). G2 is an arbitrary name for the common ear-linked reference. The impedance of the recording electrodes was monitored during data acquisition and was always below 5 k $\Omega$ . The last three channels (in red) show the horizontal and vertical electro-oculogram and the electrocardiogram. These channels have been added to reveal any ocular or electrocardiographic artifacts. Both pages in the figure encompass a recording period of 15 seconds.

efferents to the cerebral cortex (Edlow et al., 2012). Furthermore, ARAS nuclei project to the hypothalamus, integrating arousal with autonomic function and circadian rhythms (Morin, 2013), as well to the cholinergic neurons of the basal forebrain, contributing to cortical activation (Fuller et al., 2011).

It has recently been proposed that disconnection of specific brainstem arousal nuclei from the thalamus and basal forebrain induces traumatic coma (Edlow et al., 2013). The nature of the ascending arousal control system, characterized by multiple neural pathways, explains the possibility of emerging from traumatic coma when some components, but not the entire system, are disrupted. The pathophysiology of hypoxic coma is less well characterized and most likely involves both damage of the ascending arousal control system at subcortical level (i.e., the thalamus) and widespread cortical damage. Indeed, widespread cortical damage may result in inability to arouse cortical areas (Weiss et al., 2007). On the basis of these concepts, the disruption of consciousness in coma can be characterized as a process that, depending on the etiology, differentially affects some or all parts of a multilevel system, whose main components are the brainstem (ARAS), thalamus (activating cortex nuclei) and cerebral cortex.

A poor outcome of coma occurs when either i) the entire multilevel system is involved in the context of an irreversible disruption of brain function (brain death), or ii) ascending arousal control is recovered, but not awareness, which is primarily dependent on the cortical regions (transition into UWS). The condition of the patient described in this report did not evolve in either of the above ways, as he remained in a comatose state. All the clinical, neurophysiological and neu-

roimaging data collected indicated massive brain damage involving the brainstem and the subcortical and cortical regions of the ascending wakefulness control system. An important point to note is that the patient's brain injury had a twofold cause, i.e. traumatic followed by hypoxic damage. This unusual condition probably led to both a disconnection of the ARAS brainstem nuclei from the thalamus and basal forebrain (typical of traumatic coma), and thalamic and cortical damage (typical of hypoxic coma). It is likely that, as a consequence, all of the major systems involved in wakefulness control were critically affected.

Clinical, neurophysiological and neuroimaging data suggest that LLC may constitute the most severe consciousness disorder, being a condition that falls just short of brain death. In this patient, FDG PET showed islands of preserved brain metabolism in the anterior regions of the frontal lobes. Although the patient's overall brain metabolism was severely depressed, these findings are different from those of brain death, in which FDG PET typically shows absence of neuronal function in the whole brain (Laureys et al., 2004). Thus, the term "long-lasting" should be preferred over "chronic" coma, as "chronic" implies that it is an irreversible condition and the current data still do not show this to be the case. We propose that LLC be considered a new category of disorder of consciousness, with clinical and pathophysiological features that differ from coma, UWS, and brain death (Table I). This condition should be assumed to be present when: i) a comatose state lasts more than 4 weeks (unlike coma), without any sign of recovery of ARAS functions (unlike what is seen in UWS), and ii) clinical, neurophysiological and neuroimaging data demonstrate massive brain damage in which both brainstem and cortical functions are severely affected, but not completely abolished (unlike what is seen in brain death). There is also likely to be bilateral involvement of the thalamus in LLC (Schiff, 2008). However, these concepts need to be confirmed by findings obtained from other cases.

The ethical issues raised by LLC are considerable. Given the peculiar features of this condition, specific ethical guidelines to govern the care of affected patients are mandatory. The need for such guidelines is even more pressing in the cases of patients who did not specify their end-of-life decisions. In accordance with current Italian law, the patient described in this report received all the essential care needed to support his life functions (i.e., mechanical respiration, artificial hydration and alimentation), to treat complications (i.e., infections), and to promote an improvement in his consciousness state (i.e., specific rehabilitation).

In conclusion, in this report we have described a case of LLC, a new type of disorder of consciousness resulting from a widespread disruption of the ascending arousal control system and characterized by persistence of a state similar to coma. We believe that this description may be useful for identifying other patients in LLC, in either intensive or post-intensive clinical settings. We also hope that this report will stimulate the scientific community to undertake studies aimed at identifying the prevalence of LLC, to

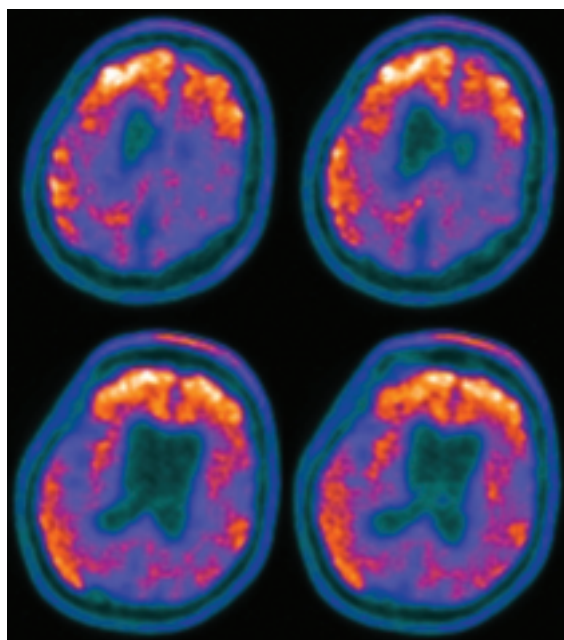

Figure 3 - Brain glucose metabolism. Visual and statistical analysis of FDG PET data revealed widespread and severe cerebral hypometabolism, except in the anterior regions of both frontal lobes.

Table 1 - The primary distinguishing features of disorders of consciousness.

Disorder of consciousness	Clinical behavior	Pathophysiology	Evolution
MCS	Minimal, but clear, evidence of self or environmental awareness.	Impairment of cortical functions to a level just above the minimum required to have awareness.	May last indefinitely or may evolve to a higher level of consciousness.
UWS	Dissociation between wakefulness (recovered) and awareness (lacking).	Impairment of cortical functions below the minimum required for awareness.	May last indefinitely or may evolve to a higher level of consciousness (MCS).
Coma	State of unarousable unconsciousness lasting less than four weeks.	Transitory impairment of the brain's ARAS.	May evolve to: 1) Full recovery of consciousness, 2) A disorder of consciousness (MCS, UWS or LLC), or 3) Brain death.
<b>LLC</b>	<b>State of unarousable unconsciousness lasting more than four weeks.</b>	<b>Long-lasting impairment of the brain's ARAS.</b>	<b>Unknown.</b>
Brain death	State of irreversible unarousable unconsciousness.	Irreversible loss of the entire brain's functions.	No evolution is possible. This state is equivalent to death.

Abbreviations: ARAS=ascending reticular activating system; LLC= long-lasting coma; MCS=minimally conscious state; UWS=unresponsive wakefulness syndrome.

Long-lasting coma may represent a disorder of consciousness with specific clinical and pathophysiological features. Details on clinical and pathophysiological features of other disorders of consciousness may be found in: Giacino et al., 2002; Young, 2009; Monti et al., 2010; Wijdicks et al., 2010; Bagnato et al., 2013.

define standard diagnostic criteria and to promote exhaustive debates about pathophysiological and ethical issues related to this condition.

## References

- Bagnato S, Boccagni C, Sant'Angelo A, et al (2013). Emerging from an unresponsive wakefulness syndrome: brain plasticity has to cross a threshold level. *Neurosci Biobehav Rev* 37: 2721-2736.
- Edlow BL, Haynes RL, Takahashi E, et al (2013). Disconnection of the ascending arousal system in traumatic coma. *J Neuropathol Exp Neurol* 72: 505-523.
- Edlow BL, Takahashi E, Wu O, et al (2012). Neuroanatomic connectivity of the human ascending arousal system critical to consciousness and its disorders. *J Neuropathol Exp Neurol* 71: 531-546.
- Fingelkurts AA, Fingelkurts AA, Bagnato S, et al (2012a). Toward operational architectonics of consciousness: basic evidence from patients with severe cerebral injuries. *Cogn Process* 13:111-131
- Fingelkurts AA, Fingelkurts AA, Bagnato S, et al (2012b). DMN operational synchrony relates to self-consciousness: evidence from patients in vegetative and minimally conscious states. *Open Neuroimaging J* 6: 55-68.
- Fuller PM, Sherman D, Pedersen NP, et al (2011). Reassessment of the structural basis of the ascending arousal system. *J Comp Neurol* 519: 933-956.
- Giacino JT, Ashwal S, Childs N, et al (2002). The minimally conscious state: definition and diagnostic criteria. *Neurology* 58: 349-353.
- Giacino JT, Kalmar K, Whyte J (2004). The JFK Coma Recovery Scale-Revised: measurement characteristics and diagnostic utility. *Arch Phys Med Rehabil* 85: 2020-2029.
- Guérit JM (1994). The interest of multimodality evoked potentials in the evaluation of chronic coma. *Acta Neurol Belg* 94: 174-182.
- Laureys S, Celesia GG, Cohadon F, et al (2010). Unresponsive wakefulness syndrome: a new name for the vegetative state or apallic syndrome. *BMC Med* 8: 68.
- Laureys S, Owen AM, Schiff ND (2004). Brain function in coma, vegetative state, and related disorders. *Lancet Neurol* 3: 537-546.
- Monti MM, Laureys S, Owen AM (2010). The vegetative state. *BMJ* 341: c3765.
- Morin LP (2013). Neuroanatomy of the extended circadian rhythm system. *Exp Neurol* 243: 4-20.
- Royal College of Physicians (2003). The vegetative state: Guidance on diagnosis and management [Report of a Working Party]. Royal College of Physicians, London.
- Schiff ND (2008). Central thalamic contributions to arousal regulation and neurological disorders of consciousness. *Ann N Y Acad Sci* 1129: 105-118.
- Seel RT, Sherer M, Whyte J, et al (2010). Assessment scales for disorders of consciousness: evidence-based recommendations for clinical practice and research. *Arch Phys Med Rehabil* 91: 1795-1813.
- Weiss N, Galanaud D, Carpentier A, et al (2007). Clinical review: prognostic value of magnetic resonance imaging in acute brain injury and coma. *Crit Care* 11: 230.
- Wijdicks EF, Varelas PN, Gronseth GS, et al (2010). Evidence-based guideline update: determining brain death in adults: report of the Quality Standards Subcommittee of the American Academy of Neurology. *Neurology* 74: 1911-1918.
- Young GB (2009). Coma. *Ann N Y Acad Sci* 1157: 32-47.