Corticocortical Evoked Potentials in Eloquent Brain Tumor Surgery. A Systematic Review

Lapo Bonosi¹, Angelo Torrente², Filippo Brighina², Cateno Concetto Tito Petralia¹, Pietro Merlino³, Chiara Avallone¹, Vincenzo Gulino¹, Roberta Costanzo¹, Lara Brunasso¹, Domenico Gerardo Iacopino¹, Rosario Maugeri¹

Key words

Brain surgery

- CCEPs
- Corticocortical evoked potentials
- Intraoperative monitoring
- Language network
- Oncofunctional balance

Abbreviations and Acronyms

CCEP: Corticocortico evoked potential **MRI**: Magnetic resonance imaging

From the ¹Department of Biomedicine Neurosciences and Advanced Diagnostics, Neurosurgical Clinic, AOUP "Paolo Giaccone", Post Graduate Residency Program in NeurologiSurgery, School of Medicine, University of Palermo, Palermo; ²Department of Biomedicine, Neurosciences and Advanced Diagnostics, University of Palermo, Palermo; and ³Department of Neuroscience, Psychology, Pharmacology and Child Health, Neurosurgery Clinic, Careggi University Hospital and University of Florence, Florence, Italy

To whom correspondence should be addressed: Lapo Bonosi, M.D. [E-mail: lapo.bonosi@gmail.com]

Lapo Bonosi and Angelo Torrente are co-first authors.

Citation: World Neurosurg. (2024) 181:38-51. https://doi.org/10.1016/j.wneu.2023.10.028

Journal homepage: www.journals.elsevier.com/worldneurosurgery

Available online: www.sciencedirect.com

1878-8750/© 2023 The Author(s). Published by Elsevier Inc. This is an open access article under the CC BY-NC-ND license (http://creativecommons.org/licenses/by-nc-nd/4.0/).

INTRODUCTION

Since the early 1990s, there has been a lively debate on how extended the resection of gliomas must be.^{1,2} Nowadays it is unthinkable to consider gross total resection in certain eloquent brain areas due to the proximity of functional areas, which increases the risk of permanent postoperative neurological disturbances. In this context, the patient's quality of life must be paramount in the surgeon's choice of the surgical strategy.^{3,4} This represents a difficult challenge for the neurosurgeon: to resect as much tumor leaving the as possible, patient unimpaired and ideally independent, finding a compromise between surgical excision of the tumor and preservation not only of motor functions, but also

Eloquent brain tumor surgery involves the delicate task of resecting tumors located in regions of the brain responsible for critical functions, such as language, motor control, and sensory perception. Preserving these functions is of paramount importance to maintain the patient's guality of life. Corticocortical evoked potentials (CCEPs) have emerged as a valuable intraoperative monitoring technique that aids in identifying and preserving eloguent cortical areas during surgery. This systematic review aimed to assess the utility of CCEPs in eloquent brain tumor surgery and determine their effectiveness in improving patient outcomes. A comprehensive literature search was conducted using electronic databases, including PubMed/Medline and Scopus. The search strategy identified 11 relevant articles for detailed analysis. The findings of the included studies consistently demonstrated the potential of CCEPs in guiding surgical decision making, minimizing the risk of postoperative neurological deficits, and mapping functional connectivity during surgery. However, further research and standardization are needed to fully establish the clinical benefits and refine the implementation of CCEPs in routine neurosurgical practice.

notably neurocognitive tasks. Hence, a new term was coined that describes the core of this ideal: maximal safe resection. 5,6

Duffau's group has long worked to establish this ideal in modern glioma surgery, considering "gross total tumorectomy as removing only the top of the iceberg."^{7,8} Thanks to the progressive technological advances in neuroimaging and neurophysiological monitoring, it has been well established that the nervous system is an interconnected and intercommunicating network of neurons.9 Mapping the macroscale connections of the human brain (macroscale connections are pathways created by bundles of nerve fibers) and deciphering these networks have allowed the creation of the basis of the human connectome, which describes the comprehensive set of neuronal connections of the human central nervous system.^{10,11} If a macroscale exists, however, the presence of a microscale of the gene expression profiles and cytoarchitecture of neurons is implied, and the cross-link between these 2 levels of the connectome hierarchy is permitted by the mesoscale of cortical circuits, a range of different scales that together connect the 2 extremes, creating a deep and thorough, but mainly plastic, network of neurons that collectively define the three-dimensional space in which limbic, motor, and somatosensory functions develop and integrate.¹²⁻¹⁴

Awake surgery associated with other intraoperative neuromonitoring techniques is the gold standard approach in eloquent brain tumors, but not all patients are viable candidates.¹⁵⁻¹⁹ Corticocortical evoked potentials (CCEPs) are a relatively new means for intraoperative monitoring of neurological pathways. CCEP monitoring involves the recording of electrical signals from electrodes implanted in different areas of the brain cortex. By applying single-pulse electrical stimulation to one cortical zone and recording the resulting CCEPs from functionally connected areas, information about the functional connectivity and the interaction between different brain regions can be obtained.20-22

The protocol applied for mapping the language cortex has been described by Matsumoto et al.^{23,24} The area is preliminarily mapped using preoperative images and anatomical landmarks or

through neurophysiological guidance techniques such as direct cortical singlepulse electrical stimulation using probes or subdural electrodes. The parameters for single-pulse electrical stimulation across the studies evaluated involve bipolar mounting, square-wave electrical pulses with a pulse width of 0.3-300 ms, a frequency of 1-1500 Hz, and an amplitude of 1-35 mA. The stimulation is performed until clinical symptoms or afterdischarges are observed.

The mapping is typically performed using 2 subdural electrodes stimulating, for instance, Broca area and recording the evoked responses from another area, such as Wernicke area, known to be connected by the arcuate fasciculus. In this context, CCEP mapping represents a form of evoked effective connectivity, helping neurosurgeons in the safe removal of brain tumors in an eloquent area.²⁵ The choice of different stimulation parameters is assessed directly by the neurosurgeon based on the specific situation, considering 3 fundamental aspects: the surgical setting, the surgical procedural damage to be avoided to reduce the deficit rate, and the surgeon's own

experience in using CCEPs. CCEPs typically consist of 4 consecutive voltage peaks called PI, NI, P2, and N2, where NI and N2 are negative peaks and PI and P2 are positive peaks. However, studies on CCEPs have so far mainly focused on monitoring NI, which is attributed to the excitation of pyramidal cells. Moreover, NI is usually more pronounced in the recorded signal than the other peaks, which designates it as the most characteristic feature to be studied (Figure 1).²⁶

In this review, we aimed to analyze how CCEP mapping provides crucial insights into the effective connectivity of the nervous system and can assist neurosurgeons in the safe removal of brain tumors, in particular monitoring speech function preoperatively, intraoperatively, and postoperatively.

MATERIALS AND METHODS

Search of the Literature

This systematic review was conducted according to the Preferred Reporting Items for Systematic Reviews and Meta-Analyses statement (Figure 2).²⁷ We performed a

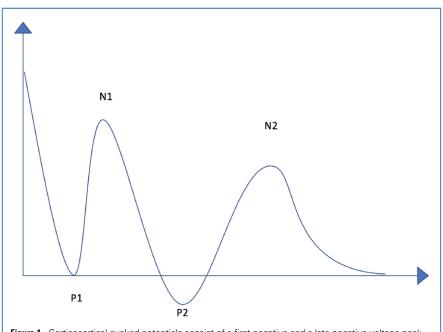

Figure 1. Corticocortical evoked potentials consist of a first negative and a late negative voltage peak, N1 and N2, respectively. The N1 peak is visually identified as a first negative deflection distinguishable from a stimulus artifact. The amplitude of N2 is measured from the preceding positive peak. P1 and P2 refer to positive voltage peaks.

broad systematic literature search in PubMed/Medline and Scopus electronic databases for all studies investigating the usefulness and efficacy of CCEPs in eloquent brain tumor surgery.

We searched all studies published up to March 26, 2023. The following Medical Subject Headings terms were used: "intraoperative monitoring" AND "strategies" AND "brain tumor," "cortico-cortical evoked potentials" AND "brain surgery," "neurophysiology monitoring" AND "brain tumor," "brain mapping" AND "CCEPs" AND "surgery," "CCEPs" AND "brain tumor," "outcome" AND "CCEPs" AND "brain surgery," "CCEPs" AND "brain" AND "tumor "AND "surgery" AND "outcome." To avoid the potential omission of relevant studies, we manually screened reference lists of articles included. Duplicate articles were eliminated using Microsoft Excel Version 16.37 (Microsoft Corp., Redmond, Washington, USA).

Study Selection and Risk of Bias Assessment

The research strategy initially relied on title and abstract analysis. The full text of an article was retrieved for further investigation if the title and abstract met the inclusion criteria. The data collection process was conducted without the use of any automated tools. Two independent reviewers (C.A. and V.G.) screened all titles and abstracts for eligibility. Disagreement was resolved with discussion and consensus, and when discussion failed to lead to consensus, a third researcher mediated (L.B.). We used the JBI critical appraisal tool for the risk of bias assessment of included studies.²⁸ The JBI critical appraisal tool was developed by an international working group and approved by the JBI Scientific Committee following extensive peer review.²⁸ It consists of a 10-question checklist for case series or cohort studies. The reviewer can answer "yes," "no," "unclear," or "not applicable." No automatic tools were used in the screening and selection phases. Ethical approval and patient consent were not required for this study.

Study Eligibility Criteria Inclusion criteria were the following.

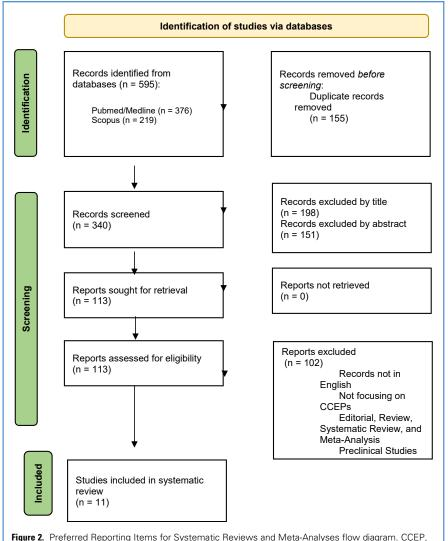

corticocortical evoked potential.

- Articles focusing on the use of CCEPs in brain eloquent tumor surgery
- Articles written in English
- Clinical studies
- Studies including a main population of patients >18 years old.

Exclusion criteria were as follows.

- Articles not in English
- Reviews, systematic reviews, metaanalyses, and editorials
- Preclinical studies
- Pediatric population

• Studies evaluating intraoperative monitoring techniques other than CCEPs.

Data Extraction

After selecting relevant studies according to the above-listed criteria, the data extracted from each article were first author and publication year, country, study design, number of patients examined, patient demographics (age and sex), function monitored, lesion location and histology, preoperative neurological status, type of anesthesia, CCEP parameters, neurological outcomes, and follow-up time.

RESULTS

Data Selection and General Features of Studies

A total of 595 articles were collected. After removing 155 duplicates, 440 articles were reviewed. Of these, 198 were excluded by title, and 151 were excluded by abstract. Finally, the literature search yielded 11 eligible articles for data extraction. These studies, conducted between 2014 and 2023, spanned multiple countries, indicating a widespread interest in exploring the potential of CCEPs in brain tumor surgery. Most of the included articles (8 of 11) were case series (Tables 1 and 2).

Study Characteristic and Data Analysis

Data of 125 patients were collected. Mean age was 48 ± 10.6 years, with a male predominance (males/females = 59/40; not specified for 26 patients in 1 study). The postoperative follow-up periods varied across the included studies, ranging from 2 weeks to 2 years.

The linguistic component was the function through which patients' outcomes were assessed across the preoperative, intraoperative, and postoperative phases in all included studies. Therefore, it appears to be the domain that at the present time can be monitored more precisely throughout the surgical process allowing neurosurgeons to monitor safe resection while performing brain tumor surgery.

The histology and the location of the lesions described were very heterogeneous, spanning from high-grade to low-grade tumors and benign lesions as well. These lesions were located within different areas. These findings suggest the necessity for individualized surgical approaches and the importance of tailored intraoperative monitoring techniques for each patient. Data regarding tumor histology and location, and preoperative neurological symptoms are summarized in Figures 3–5.

Interestingly, in most cases, the speech disorders that were present preoperatively or that appeared immediately after surgery recurred after about 6 months. In many cases, the disorder appeared later in a transient manner. The repetition disorder and phonemic paraphasia continued until the final follow-up in only I case. These findings emphasize the importance of

CCEPS IN ELOQUENT BRAIN TUMOR SURGERY

Author, Year	Country	Study Design	Number of Patients	Age (years), Mean \pm SD (range)	Sex
Yamao et al., 2014 ²⁹	Japan	Case series	6	33 ± 9 (19–44)	2 M, 4 F
Saito et al., 2014 ²⁵	Japan	Case series	12	35 ± 12 (21-58)	10 M, 2 F
Tamura et al., 2016 ³⁰	Japan, Austria, and USA	Case series	5	54 ± 17 (28-75)	3 M, 2 F
Yamao et al., 2017 ³¹	Japan	Case series	19	46 ± 16 (19-72)	10 M, 9 F
Ookawa et al., 2017 ³²	Japan	Case series	7	57 ± 21 (22-82)	5 M, 2 F
Nakae et al., 2020 ³³	Japan, USA, and England	Case series	12	48 ± 18 (25-79)	6 M, 6 F
Cattaneo et al., 2020 ³⁴	Italy	Case series	17	63 ± 14 (39-79)	10 M, 7 F
Filipiak et al., 2021 ²⁶	France	Pilot study	8	39 ± 14 (23-66)	3 M, 5 F
Saito et al., 2022 ³⁵	Japan	Case series	7	45 ± 10 (34-63)	5 M, 2 F
lshankulov et al., 2022 ³⁶	Russia	Pilot study	26	Not specified	Not specified
Vega-Zelaya et al., 2023 ³⁷	Spain	Prospective	6	52 ± 4.2 (31-62)	5 M, 1 F

long-term monitoring and the need to assess speech outcomes beyond the immediate postoperative period.

In 4 studies, all patients underwent general anesthesia, including the prospective study Vega-Zelaya et al.³⁷ In 4 other studies, patients were operated on using an awake technique. Furthermore, 3 studies described a mixed cohort in which some of the patients were operated on under full sedation and some underwent awake surgery. Finally, in 1 study the anesthesia protocol was not outlined.

In 9 studies analyzing language lateralization, dominancy was found in the left hemisphere, while hemisphere dominancy was not specified in 2 studies. The preoperative investigations used for preoperative planning were also evaluated as well as the use of diagnostic imaging such as multimodal magnetic resonance imaging (MRI) with any three-dimensional reconstructions (2 studies); tractography (5 studies); spectrography (2 studies); functional MRI (6 studies); and positron emission tomography with 11Cmethionine, ¹¹C-choline, and ¹⁸F-

fluorodeoxyglucose (I study). In I study, a speech therapy evaluation was conducted to evaluate the initial language deficit. Details on the recording methods used in each study are shown in Table 2.

Parameters Evaluation

The analysis of CCEP parameters, particularly the amplitude of the NI wave, provided insights into the effective connectivity of the brain regions involved. Many studies have considered the NI wave amplitude of CCEP as a standard marker of effective connectivity, defining it as an

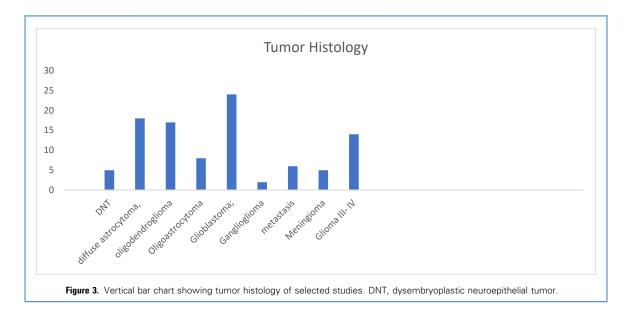

CCEPS IN ELOQUENT BRAIN TUMOR SURGERY

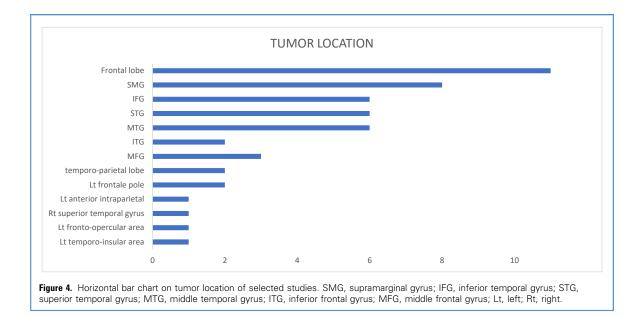

early negative signal deviation with a peak latency of 10–30 ms. This marker of connectivity has promise as a valuable indicator of postoperative outcomes, and it has been described as a useful tool to help surgeons in optimizing resection strategies, while minimizing the risk of postoperative language deficits. The frequency of stimulation was highly heterogeneous with a mean of 46.5 ± 248.2 Hz. Of 11 studies, 4 set the stimulation frequency at 1 Hz, and 2 set the stimulation frequency from 1 to 1500 Hz. The mean intensity of stimulation was set at 11 \pm 6.2 mA. In 1 study, the intensity was increased gradually from 5 mA until the effect was attained. Amplitude of stimulation data was heterogeneous (34 \pm 90.6 ms), although most studies were set 0.3 ms. Another wave that has been studied for its clinical interest is the N2 wave. This is a later negative deflection that occurs approximately 200–350 ms after the stimulus has been delivered. The N₂ wave is often observed while performing higherlevel cognitive processes, such as tasks requiring cognitive control or response inhibition. Matsumoto et al.²² reported a larger distribution of the N₂ wave compared with the N₁ wave suggesting the existence of a broader neuronal network underlying the speech function than previously described.

However, in a subsequent study by the same group, while performing CCEP

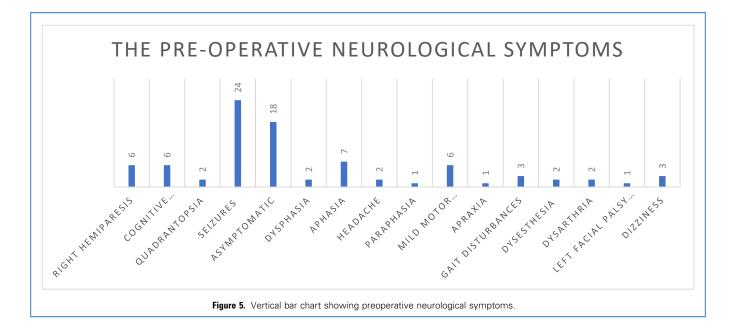

recordings the authors decided to consider only the N1 wave, as the N2 wave did not show a clear peak that could be used for standardized recording.²³ Evaluating the findings from other international groups, it emerges that for an unequivocal interpretation of the link between N1 and N2, implementing techniques to silence the N2 wave obtains a better recording of the NI wave. In this context a novel approach for enhancing the signal-tonoise ratio and automatically detecting event-related potentials in single trials could overcome this issue.³⁸ Therefore, as discussed above, from our review it appears that the most important wave to predict neurological outcome after surgery is the N1 wave. However, further studies are ongoing, and new possible interactions are under evaluation that show promising applications in brain surgery for tumor resection.

Risk of Bias Assessment

Through the JBI checklist for assessment of study risk of bias, we stratified the quality of each included article into 3 groups: low, moderate, and high quality. The bias risk assessment showed that, among the included articles, 11 respected the JBI criteria for a high-quality study (with \geq_7 positive answers). However, it should be emphasized how most studies did not evaluate the presence of confounding factors and a strategy to deal with them. Furthermore, some of the included studies did not report adequate complete and consecutive inclusion of the participants, thus creating a possible bias in the patient selection process. Finally, another aspect to consider in the possible genesis of bias lies in the fact that the JBI checklist was compiled by one of the authors and thus itself subject to possible interpretive bias. However, because each article summarized key lessons regarding the background of diseases, clinical practice, and outcomes, we decided to include all screened studies in our review.

Modality of CCEP Recording

All the studies shown in **Table 2** used CCEPs to monitor language function except for the study by Cattaneo et al.,³⁴ which focused on motor function. Cattaneo et al.³⁴ evaluated motor evoked potentials using transcranial electrical stimulation. Motor evoked potential

monitoring, from the dura mater opening onward, was performed using a strip electrode (6-contact strip electrode with a diameter of 2.5 mm, distance of 10 mm; contact strip 0.7 mm thin, 10 mm wide). Direct cortical electrical stimulation was applied to the precentral gyrus and to the parietal cortex using a 6- or 8-contact strip electrode, demonstrating by dual cortical stimulation the existence of a distributed system of connections from the posterior parietal cortex to the ipsilateral primary motor cortex. In the studies by Saito et al.,^{25,35} Tamura et al.,³⁰ Yamao et al.,³¹ and Ookawa et al.,³² 2 adjacent electrodes were used in bipolar mode with a square wave of constant current with alternating polarity (pulse width 0.3 ms, frequency I Hz). The electrodes had a recording diameter of 3 mm and were spaced I cm apart. In the study by Filipiak et al.,²⁶ the electrodes, with a diameter of 4 mm, were positioned with a center-to-center distance of 10 mm between the electrodes, and depending on the space, 2 or 3 recording strips were placed. Their configuration comprised 1 or 2 short strips with 4 electrodes each and/or a longer strip with 6 electrodes, for a total of 8, 10, or 14 recording electrodes. In the studies by Tamura et al.³⁰ and Yamao et al.,³¹ the maximum intensity was 15 mA. The bandpass filter for data acquisition was between 1 and 1000 Hz, with a sampling rate of 2000 Hz per channel. Responses were averaged using stimulus onset as a prestimulus trigger, with and poststimulus periods of 100 ms and 800 ms, respectively. In each session, at least 5 points in the temporal region were stimulated, and at least 2 trials of 30 responses were recorded to test the reproducibility of CCEPs. In the studies by Vega-Zelaya et al.³⁷ and Saito et al.,^{25,35} the bandpass filter for data acquisition was set to 5-1500 Hz with a sampling frequency of 5000 Hz for each channel. In both studies by Saito et al.,^{25,35} the stimulus intensity increased steadily from 2 mA using gradual 1-mA increments until a response was obtained or abnormalities were detected on electrocorticography. al.³⁷ Vega-Zelava et also used electrocorticography to monitor brain responses during electrical stimulation to identify the presence of epileptiform patterns (postdischarge). Electrical stimulation was performed with direct cortical stimulation using a grid of 4×5 electrodes 1.2 mm in diameter and 1 cm center to center using 3 single monophasic pulses of 1-ms duration and separated by 1 second. Finally, in the study by Ookawa et al.,³² the sampling frequency was set at 2000 Hz. In each session, the average of at least 2 trials of 50 responses was calculated separately to confirm the reproducibility of the responses.

DISCUSSION

Language Brain Network: Wiring Across Cortical and Subcortical Areas

Until about the end of the 20th century, some specific functions, including language, were thought to be localized and carried out by precise cortical brain areas.^{39,40} However, with the introduction of dynamic neural network theory and the advent of connectomics, it became increasingly apparent that the localizationist theory was partial and insufficient to explain all the nuances of language.41,42 Since then, many studies have been conducted to assess the brain areas and white matter bundles implicated in the genesis and comprehension of language, emphasizing how this function is performed by multiple actors, each implicated in certain aspects of language.43 This new vision led to the development of the dual stream model of the language. As this topic is beyond the scope of our review, we refer readers to other texts for a better definition of it.43-47 Briefly, the language brain network consists of complex interconnected areas that together support different aspects of language processing and production. This network understands and generates spoken and written language as well as higher-level language processes such as semantic comprehension and sentence analysis. Several key components of the language brain network play an important role, such as Broca and Wernicke areas, arcuate fasciculus, inferior fronto-occipital frontotemporoparietal fasciculus. network, basal ganglia, cerebellum, and many others.⁴⁸⁻⁵² These components, among others, are distributed networks

Author, Year	Tumor Location		Language Dominancy	Histology	Preoperative Neurological Status	Preoperative Imaging	Type of Anesthesia	Frequency, Intensity, and Amplitude	CCEP Registration Modes	Clinical and Neurophysiological Outcomes, Range of Functional Damage	Follow Up
Yamao et al., 2014 ²⁹	INS, STG (1); Ins, STG MTG (1); AG, SMG, PoCG (2); IFG (1); SMG (1) All left	Language		Anaplastic astrocytoma (1); astrocytoma grade II —III (1); DNT (2); diffuse astrocytoma (1); oligodendroglioma (1)	Right hemiparesis (1); cognitive impairment (1); quadrantopsia (1); seizures (4); asymptomatic (1)	fMRI and tractography	General anesthesia		Conventional cortical electrical stimulation at 50 Hz (square- wave pulse of alternating polarity with a pulse width of 0.3 ms, 3—5 seconds, 5—12 mA)	Postoperative speech impairment occurred in 2 cases, for which they followed up at 3 and 6 months. N1 amplitude increased by average of 116 μ V (96–139), increased by 60% at the site of maximum CCEP response. Onset latency changed by average of 1.0 ms and peak latency changed by average of 0.7 ms In 4 cases there was no reduction of N1 amplitude; in 10 cases it was reduced by 12% and 32% after tumor resection	3 month
Saito et al., 2014 ²⁵	Middle frontal (3); insula (3); inferior frontal (2); inferior parietal (4) All left	Language	All left dominancy	Anaplastic oligodendroglioma (3); oligodendroglioma (4); anaplastic oligoastrocytoma (3); glioblastoma multiforme (1); oligoastrocytoma (1)	Asymptomatic (10); mild dysphasia (2)	MRI precontrast and postcontrast and PET with ¹¹ C-methionine, ¹¹ C-choline, and ¹⁸ F-FDG	Awake	5—1500 Hz, 3—12 mA, 48—98 ms		In the immediate postoperative period, 10 of 13 patients had speech impairment, all of whom recovered within 6 months (on average) after surgery During removal of the neoplasm, CCEP response was unchanged in 5 cases, decreased (up to 20%-40%) in 4, and disappeared in 3 A decrease in CCEP response was considered to occur when its amplitude reduced approximately ≥20%	
Tamura et al., 2016 ³⁰	Left frontal lobe (3); left temporal lobe (1); bilateral frontal lobe (1)	Language	All left dominancy	Glioblastoma (2); anaplastic oligoastrocytoma (1); diffuse astrocytoma (1); ganglioglioma (1)	Motor aphasia (1); mild right hemiparesis (2); convulsive seizure (1); asymptomatic (1)	In 4 cases fMRI was used. In 1 case this was not possible due to severe motor aphasia	Awake	50 Hz, 3—15 mA, 0.3 ms	CCEPs and ECoG	In 1 case aphasia had not worsened; in 2 cases transient naming difficulty occurred for 2 weeks. Postoperative courses of 2 other patients were uneventful	

LITERATURE REVIEW

Yamao et al., 2017 ³¹	INS, STG (1); INS, MTG, STG (1); AG, POCG, SMG (2); IFG (1); SMG (1); INS, ITG, MTG, MTG, STG (1); IFG, MFG, SFG (2); IFG, MFG (2); IFG, MFG, SFG (1); INS, ITG, MTG, STG (1); ITG, MTG (2); AG, SMG, SPL (1); AG, SMG (3)	age All left dominancy	 Right hemiparesis (3); cognitive deterioration (5); quadrantopsia (1); convulsions (8); asymptomatic (1); headache (1); aphasia (4)	fMRI and tractography	15 awake and 4 general anesthesia	50 Hz, 7—15 mA, 0.3 ms	Using cortical electrical stimulation and CCEPs	No patients with CCEP N1 amplitude increase had further language dysfunction after surgery. A decrease in N1 amplitude by <50% led to transient language impairment except for 1 case. One case had a 32% decrease and showed transient phonemic paraphasia probably due to partial resection of SMG. Another case with a 32% decrease had a decline in verbal fluency, but repetition was preserved. Her transient postoperative symptoms were most likely due to partial resection of IFG or subcortical resection just beneath the cortex. In 1 case with a 51.5% decrease, disturbance of repetition and phonemic paraphasia continued until final follow-up. CCEP and SCEP findings provided evidence that the surgical procedure invaded the AF In 15 patients N1 amplitude increased by average of 24.1% (2.2%—68.6%); in 5 patients N1 amplitude decreased by average of 27.5% (9.8% -51.5%). One patient had a decrease of 32% and showed phonemic paraphasia soon after surgery; she made a full recovery 3 months after the surgery. In 1 case N1 amplitude decreased from 233 μ V to 158 μ V (-32%) after tumor resection. In 1 case N1 amplitude decreased from 246 μ V to 403 μ V (-9.8%) CCEP N1 amplitude decline of
								tumor resection. In 1 case N1 amplitude decreased from 446

CCEP, corticocortical evoked potential; INS, insula; STG, superior temporal gyrus; MTG, middle temporal gyrus; AG, angular gyrus; SMG, supramarginal gyrus; PoCG, postcentral gyrus; IFG, inferior frontal gyrus; DNT, dysembryoplastic neuroepithelial tumor; fMRI, functional magnetic resonance imaging; MRI, magnetic resonance imaging; PET, positron emission tomography; FDG, fluorodeoxyglucose; ECoG, electrocorticography; ITG, inferior temporal gyrus; MFG, middle frontal gyrus; SFG, superior frontal gyrus; SPL, superior parietal lobule; WHO, World Health Organization; GBM, glioblastoma multiforme; SCEP, subcortico-cortical evoked potentials; AF, arcuate fasciculus; pO/pT, pars Opercularis/pars Triangularis; 3D, three-dimensional; TIVA, total intravenous anesthesia; EEG, electroencephalography; IOM, intraoperative monitoring; FLA, frontal language area.

*BrainSuite software (https://brainsuite.org/).

CCEPS IN ELOQUENT BRAIN TUMOR SURGERY

LITERATURE REVIEW

Author, Year	Tumor Location		Language Dominancy	Histology	Preoperative Neurological Status	Preoperative Imaging	Type of Anesthesia	Frequency, Intensity, and Amplitude	CCEP Registration Modes	Clinical and Neurophysiological Outcomes, Range of Functional Damage	Follow- Up
Ookawa et al., 2017 ³²	Left SFG (2); left IFG (2); left anterior frontal (1); left frontal pole (1); left sphenoid ridge (1)		All left dominancy	Oligodendroglioma (4); glioblastoma multiforme (1); metastatic brain tumor (1); meningioma (1)	Mild paraphasia (1); mild motor weakness (1); asymptomatic (5)	fMRI and tractography	and 1 general anesthesia	1 Hz, 10 mA, 0.3 ms		During early postoperative period, transient impairment of speech was noted in 3 patients, and mild verbal apraxia was noted in 1 patient. Among these patients, 1 patient showed an impairment of object naming during awake surgery, whereas no language deficit was detected in 2 patients; language symptoms were unable to be evaluated owing to insufficient arousal state in 1 patient during the surgeries. All patients recovered language function within 8 weeks Amplitude of N1 was 20.3 174.9 mV (median 49.0 mV) in SFG from p0/pT stimulation, whereas it was 28.8312.0 mV (median 101.9 mV) in p0/ pT from SFG stimulation. Amplitudes of N1 tend to be larger in p0/pT from SFG stimulation than in SFG from p0/pT stimulation; however, the difference was not significant	
Nakae et al., 2020 ³³	Not specified	Language	dominancy	Diffuse astrocytoma (2); glioblastoma (5); anaplastic astrocytoma (2); dysembryoplastic neuroepithelial tumor (1); anaplastic oligoastrocytoma (2)	Motor aphasia (1)	fMRI	General anesthesia		32 channels; square-wave electrical pulses of alternating polarity with a pulse width of 0.3 ms were delivered at 1 Hz	-	_

Cattaneo et al., 2020 ³⁴	Right postcentral (1); right frontal (1); right postrolandic (1); left anterior intraparietal (1); left prerolandic gyrus (1); left frontal parasagittal (2); right parietotemporal lobe (3); right prerolandic gyrus (1); left SFG (1); rolandic gyrus (1); left SFG (1); right STG (1); left temporal lobe (1); left temporopolar (2)	Motor	All left dominancy		Apraxia, gait disturbances, dysesthesia, weakness on right side (1); gait ataxia, dysarthria (1); left facial palsy of central type (1); dysesthesia and weakness of right arm and face, mild language deficits (1); leg weakness (1); headache (1); right leg weakness (1); generalized seizures (2); mood change (1); dizziness, gait ataxia (1); focal seizures, dizziness, left homonymous hemianopia (1); focal seizures, mild language deficits (1); right-side weakness, mild language deficits (1)	MRI with 3D reconstructions (with BrainSuite*)	General anesthesia (TIVA)	250 Hz, 15 —35 mA, 0.5 ms	Simultaneous acquisition of EEG, ECoG, EMG, and IOM	_	-
Filipiak et al., 2021 ²⁶	Left fronto-opercular; left frontal; right frontotemporo- insular; left frontal; left temporal; left temporo-insular; left temporal; left supplementary motor area	_	not	Glioblastoma <i>IDH</i> wild type (grade IV) (3); astrocytoma <i>IDH</i> mutant (grade II) (2); oligodendroglioma <i>IDH</i> mutant (grade II) (2); astrocytoma IDH wildtype (III)	Not specified	MRI and tractography	Awake		Strips were used in alignment with cortical endings of AF and superior longitudinal fasciculus III. A 32-channel signal amplifier and a sampling frequency of 2 kHz were used	streamline lengths and counts	-
Saito, et al., 2022 ³⁵	MFG; precentral gyrus; IFG; FLA	Language	Dominant hemisphere not specified	Grade III gliomas in 5 of 7 patients; 2 patients had a glioblastoma, <i>IDH</i> wild type and astrocytoma, <i>IDH</i> mutant, grade IV	Mild dysarthria (1); partial epilepsy (1)	MRI, fMRI and speech therapy evaluation	Awake	50 Hz, 6 mA, 0.2 ms, 1–2 seconds	6-wire strip electrodes, placed just above FLA and on temporal lobe, parallel to sylvian fissure	Speech disorders occurred in all 6 patients post-operatively (even in the 4 patients who had none pre-operatively). They all recovered their speech function between 15 days and 24 months. CCEP decreased to 10% in 1 patient, who recovered language function after 24 months. CCEP decreased 80% in 1 case; in 5 cases, CCEPs did not change. These 5 patients soon recovered language function within 2 weeks to 1 month Stop the resection of the tumor with a 50% or more reduction of CCEP as a guide.	24 months

CCEP, corticocortical evoked potential; INS, insula; STG, superior temporal gyrus; MTG, middle temporal gyrus; AG, angular gyrus; SMG, supramarginal gyrus; PoCG, postcentral gyrus; IFG, inferior frontal gyrus; DNT, dysembryoplastic neuroepithelial tumor; fMRI, functional magnetic resonance imaging; MRI, magnetic resonance imaging; PET, positron emission tomography; FDG, fluorodeoxyglucose; ECoG, electrocorticography; ITG, inferior temporal gyrus; MFG, middle frontal gyrus; SFG, superior frontal gyrus; SPL, superior parietal lobule; WHO, World Health Organization; GBM, glioblastoma multiforme; SCEP, subcortico-cortical evoked potentials; AF, arcuate fasciculus; pO/pT, pars Opercularis/pars Triangularis; 3D, three-dimensional; TIVA, total intravenous anesthesia; EEG, electroencephalography; IOM, intraoperative monitoring; FLA, frontal language area. *BrainSuite software (https://brainsuite.org/).

Continues

47

CCEPS IN ELOQUENT BRAIN TUMOR SURGERY

LITERATURE REVIEW

Author, Year	Tumor Location		Language Dominancy	Histology	Preoperative Neurological Status	Preoperative Imaging	Type of Anesthesia	Frequency, Intensity, and Amplitude	CCEP Registration Modes	Clinical and Neurophysiological Outcomes, Range of Functional Damage	Follo Up
shankulov et al., 2022 ³⁶	Eloquent areas (not otherwise specified)	Language	Dominant hemisphere not specified	Brain gliomas in eloquent areas	Not specified	Not specified	Not specified		32-channel CCEPs and a pair of subdural electrode strips. One electrode was placed in Broca area; the second electrode was located on the surface of the upper temporal gyrus in its posterior parts and supramarginal gyrus. Duration of signal recording after stimulation was 300 ms	Demonstrated possibility of predicting speech dysfunctions based on CCEP data obtained before main stage of glial tumor resection	-
/ega- Zelaya et al., 2023 ³⁷	Frontal (3); frontoparietal (2); temporoparietal	Language	Left dominant hemisphere	Astrocytoma IV, glioblastoma IV (3); oligodendroglioma II, glioblastoma II	Seizure (7); aphasia	MRI, spectroscopy and tractography	General anesthesia	10—1500 Hz, from 5 mA using stepwise increments of 5 mA until effect was attained, 1 ms		One years after surgery; 5 of 7 patients were asymptomatic; in 1 patient seizures persisted, and in 1 patient the same mild dysarthria as before surgery persisted. None of the patients had aggravated symptoms due to iatrogenic damage At 1-year follow-up, 5 patients were asymptomatic; 1 still had mild dysarthria and 1 still had seizures CCEP alert criterion was set at a reduction in amplitude of >20%	11 mon

Triangularis; 3D, three-dimensional; TIVA, total intravenous anesthesia; EEG, electroencephalography; IOM, intraoperative monitoring; FLA, frontal language area.

*BrainSuite software (https://brainsuite.org/).

asleep a good gical process, minimizing the risk of damage are preserving motor function.^{61,62} However, stimulation,60 navigated combined with other techniques such as Furthermore, neuronal connections within the central nervous system.^{10,56-59} When awake concept has surgery in eloquent areas.49,53,54 structural and functional bases to safemore and more accurately, to trace the assess all the various nuances of language appears to be a clear need to be able to pathways functional monitoring of CCEPs helps to assess the and surgical requirements. Continuous depending on the specific circumstances fact, patients can be either awake function, even in neurological function, especially language attention for CCEPs have been successful and gained alternative approaches. neurosurgery, over the years to be motor evoked potentials, it has proven movement estimation, in areas such as the especially when surgery was performed outcomes surgery was introduced, it demonstrated which describes the comprehensive set of has become central.55 This understanding extremely highly interconnected networks microscale systems that operate of complexity going concept of connections at different levels have shown that in the discussion of surbrain tumor surgery. intraoperative CCEPs have emerged as a valuable tool in Language Function **Usefulness of CCEPs in Monitoring** guard them, where possible, during tumor neuroscience, and neuropsychology, there established combination of neurosurgery, led suitable treatment of precision to predict postoperative during of to the during regarding motor integrity the when awake surgery highlighting their ability to monitoring transcranial intraoperative candidates human the development of the CCEP sedated patients. brain from macroscale to of In this review, valuable even in and transcortical In precentral gyrus. not all patients lesion the this scenario, the connectome, lesions, of monitoring, neurological for voluntary function, need for magnetic language monitor eloquent removal as an awake the we or In is

LITERATURE REVIEW

duction.

With

the

increasingly

well-

aspects of language

processing and pro-

that work together to support different

to critical language-related areas. Deflections of the N1 wave have been described as a reliable criterion to evaluate speech function. Yamao et al.³¹ reported that to avoid permanent speech function deficit, the NI amplitude should not decrease by >50%. Filipiak et al.²⁶ demonstrated the relationship between the structural connectivity measures obtained from diffusion MRI and the effective connectivity measures based on the propagation of CCEPs in patients with brain tumors, finding a positive correlation between streamline lengths and the delay time and amplitudes of NI peaks. These authors pointed out that brain tissue microstructure features were strictly related to the propagation of CCEPs, particularly the N1 delays and N1 amplitudes, aiming to link macrostructure and microstructure measures of brain white matter with effective connectivity measures based on CCEP monitoring.²⁶ Finally, in a recent study by Vega-Zelaya et al.,³⁷ they demonstrated how CCEPs represent a reliable neurophysiological technique to map and monitor regions associated with language function in a small group of anesthetized patients. The high correlation between alarm events and postsurgical outcomes suggested high sensitivity and specificity and that CCEPs can be used routinely in patients under general anesthesia.

Regarding the complexity of the language network, particularly interesting are the results obtained by Nakae et al.33 First, they showed how the anterior inferior frontal gyrus is connected to the anterior medium and inferior temporal gyrus. From their results, it also emerges that a parcellation based on CCEP connectivity could be clinically crucial for an eloquent area such as the inferior frontal gyrus, as it allows functional mapping without requiring the conscious cooperation of the patient. However, they also point out that at present the poor spatial resolution of CCEP-based parcellation is a limitation compared with classical MRI-based parcellation. Similarly, Ookawa et al.32 also highlighted the role of the frontal aslant tract, especially concerning speech initiation and spontaneity. In their study, through CCEP monitoring, they demonstrated a corticocortical network connecting Broca areas and superior frontal gyrus in a reciprocal manner.

Limitations and Future Perspectives in the Use of CCEPs

Although the results so far are encouraging, there are limitations and challenges associated with the use of CCEPs in clinical practice as well as exciting future possibilities. As an important limitation, it is necessary to mention the need for specialized expertise in neurophysiology and neurosurgery and the variability of signal interpretation. Not all surgical centers have access to experts who can accurately analyze and interpret the CCEP signals. Therefore, the availability of CCEP mapping may be limited to certain specialized centers, which restricts its widespread use. On the other hand, standardized protocols for CCEP mapping still need to be established. Developing standardized protocols will facilitate the adoption of CCEPs in routine clinical practice. Lastly, CCEP mapping is an invasive procedure and therefore by definition carries potential complications such as infection or hemorrhage. Minimizing the invasiveness and optimizing the safety of electrode implantation is an area of ongoing research. Despite these limitations, there are exciting future possibilities for CCEPs in brain surgery. As technology continues to advance, the quality and resolution of CCEP recordings are expected to improve. Higher-resolution electrode arrays, improved signal processing techniques, and advanced imaging modalities will enhance the accuracy and reliability of CCEP mapping.⁶² Another interesting future development will be to combine CCEPs with functional MRI or diffusion tensor imaging to provide more comprehensive understanding of the brain's functional and structural connectivity.30,63,64

Moreover, further developments in realtime signal processing and analysis will enable neurosurgeons to monitor CCEPs during surgery and receive immediate feedback. This real-time information can guide surgical decision making, allowing surgeons to modify their approach dynamically and optimize the preservation of critical brain regions. Finally, probably the most interesting development is that while CCEPs have shown promise in tumor resection in eloquent areas, their potential extends beyond this specific application. CCEP monitoring can be explored in other neurosurgical procedures, such as epilepsy surgery or deep brain stimulation, where preserving functional connectivity is crucial.

CCEPs offer valuable insights into the functional connectivity of the brain during surgery. Despite limitations related to expertise, standardization, patient selection, and invasiveness, ongoing research and technological advancements have the potential to overcome these challenges. The future of CCEPs in brain surgery looks promising, with the possibility of improved patient outcomes, enhanced surgical precision, and expanded applications in various neurosurgical procedures. However, despite the promising results reported in the selected studies, it is essential to acknowledge the limitations of this systematic review. Many of the included articles were case series, which inherently carry a lower level of evidence compared with controlled clinical studies. Moreover, the number of studies available for inclusion was relatively small, indicating a scarcity of research in this specific area.

CONCLUSIONS

The findings of this systematic review highlight the potential of CCEPs as a valuable tool in brain tumor surgery, particularly in preserving speech function. The evaluation of linguistic components and the assessment of effective connectivity provide crucial insights for surgical planning and decision making. However, further well-designed studies, including larger cohorts and controlled clinical trials, are warranted to strengthen the evidence base and establish the efficacy of CCEPs in optimizing language outcomes in patients with brain tumors.

CRedit AUTHORSHIP CONTRIBUTION STATEMENT

Lapo Bonosi: Conceptualization, Validation, Writing – review & editing, Supervision. Angelo Torrente: Conceptualization, Writing – review & editing. Filippo Brighina: Project administration. Cateno Concetto Tito Petralia: Investigation, Writing – original draft. Pietro Merlino: Writing – original draft. Chiara Avallone: Methodology, Formal analysis, Data curation, Writing – original draft, Visualization. Vincenzo Gulino: Methodology, Formal analysis, Writing – original draft, Visualization. Roberta Costanzo: Visualization. Lara Brunasso: Visualization. Domenico Gerardo Iacopino: Project administration. Rosario Maugeri: Supervision, Project administration.

REFERENCES

- Brown TJ, Brennan MC, Li M, et al. Association of the extent of resection with survival in glioblastoma. JAMA Oncol. 2016;2:1460.
- Vivas-Buitrago T, Domingo RA, Tripathi S, et al. Influence of supramarginal resection on survival outcomes after gross-total resection of IDH—wildtype glioblastoma. J Neurosurg. 2022;136:1-8.
- Barone F, Alberio N, Iacopino D, et al. Brain mapping as helpful tool in brain glioma surgical treatment—toward the "perfect surgery". Brain Sci. 2018;8:192.
- Giammalva GR, Brunasso L, Costanzo R, et al. Brain mapping-aided SupraTotal resection (SpTR) of brain tumors: the role of brain connectivity. Front Oncol. 2021;11:645854.
- Hervey-Jumper SL, Berger MS. Maximizing safe resection of low- and high-grade glioma. J Neurooncol. 2016;130:269-282.
- Bonosi L, Marrone S, Benigno UE, et al. Maximal safe resection in glioblastoma surgery: a systematic review of advanced intraoperative imageguided techniques. Brain Sci. 2023;13:216.
- Duffau H, Mandonnet E. The "onco-functional balance" in surgery for diffuse low-grade glioma: integrating the extent of resection with quality of life. Acta Neurochir. 2013;155:951-957.
- Vigneau M, Beaucousin V, Hervé PY, et al. Metaanalyzing left hemisphere language areas: phonology, semantics, and sentence processing. *Neuroimage*. 2006;30:1414-1432.
- Friston KJ. Modalities, modes, and models in functional neuroimaging. Science (1979). 2009;326: 399-403.
- IO. Sporns O, Tononi G, Kötter R. The human connectome: a structural description of the human brain. PLoS Comput Biol. 2005;1:e42.
- Elam JS, Glasser MF, Harms MP, et al. The human connectome project: a retrospective. Neuroimage. 2021;244:118543.
- Dionisio S, Mayoglou L, Cho S-M, et al. Connectivity of the human insula: a cortico-cortical evoked potential (CCEP) study. Cortex. 2019;120: 419-442.
- Haueis P. Multiscale modeling of cortical gradients: the role of mesoscale circuits for linking macro- and microscale gradients of cortical organization and hierarchical information processing. *Neuroimage*. 2021;222:117846.

- 14. Betzel RF, Bassett DS. Multi-scale brain networks. Neuroimage. 2017;160:73-83.
- Kim SS, McCutcheon IE, Suki D, et al. Awake CRANIOTOMY for brain tumors near eloquent cortex. Neurosurgery. 2009;64:836-846.
- Gupta DK, Chandra PS, Ojha BK, Sharma BS, Mahapatra AK, Mehta VS. Awake craniotomy versus surgery under general anesthesia for resection of intrinsic lesions of eloquent cortex—a prospective randomised study. Clin Neurol Neurosurg. 2007;109:335-343.
- Saito T, Muragaki Y, Tamura M, et al. Awake craniotomy with transcortical motor evoked potential monitoring for resection of gliomas in the precentral gyrus: utility for predicting motor function. J Neurosurg. 2020;132:987-997.
- Bello L, Gallucci M, Fava M, et al. Intraoperative subcortical language tract mapping guides surgical removal of gliomas involving speech areas. *Neurosurgery*. 2007;60:67-82.
- Szelényi A, Bello L, Duffau H, et al. Intraoperative electrical stimulation in awake craniotomy: methodological aspects of current practice. Neurosurg Focus. 2010;28:E7.
- 20. Gommeren H, Bosmans J, Cardon E, et al. Cortical auditory evoked potentials in cognitive impairment and their relevance to hearing loss: a systematic review highlighting the evidence gap. Front Neurosci. 2021;15:781322.
- Guggisberg AG, Honma SM, Findlay AM, et al. Mapping functional connectivity in patients with brain lesions. Ann Neurol. 2008;63:193-203.
- Matsumoto R, Nair DR, LaPresto E, et al. Functional connectivity in the human language system: a cortico-cortical evoked potential study. Brain. 2004;127:2316-2330.
- Matsumoto R, Nair DR, Ikeda A, et al. Parietofrontal network in humans studied by corticocortical evoked potential. Hum Brain Mapp. 2012; 33:2856-2872.
- Matsumoto R, Nair DR, LaPresto E, Bingaman W, Shibasaki H, Luders HO. Functional connectivity in human cortical motor system: a cortico-cortical evoked potential study. Brain. 2006;130:181-197.
- 25. Saito T, Tamura M, Muragaki Y, et al. Intraoperative cortico-cortical evoked potentials for the evaluation of language function during brain tumor resection: initial experience with 13 cases. J Neurosurg. 2014;121:827-838.
- 26. Filipiak P, Almairac F, Papadopoulo T, et al. Towards linking diffusion MRI based macro- and microstructure measures with cortico-cortical transmission in brain tumor patients. Neuroimage. 2021;226:117567.
- Page MJ, McKenzie JE, Bossuyt PM, et al. The PRISMA 2020 statement: an updated guideline for reporting systematic reviews. BMJ. 2021;10:89.
- Munn Z, Barker TH, Moola S, et al. Methodological quality of case series studies: an introduction to the JBI critical appraisal tool. JBI Evid Synth. 2020;18:2127-2133.

29. Yamao Y, Matsumoto R, Kunieda T, et al. Intraoperative dorsal language network mapping by using single-pulse electrical stimulation. Hum Brain Mapp. 2014;35:4345-4361.

CCEPS IN ELOQUENT BRAIN TUMOR SURGERY

- 30. Tamura Y, Ogawa H, Kapeller C, et al. Passive Language mapping combining real-time oscillation analysis with cortico-cortical evoked potentials for awake craniotomy. J Neurosurg. 2016;125: 1580-1588.
- 31. Yamao Y, Suzuki K, Kunieda T, et al. Clinical impact of intraoperative CCEP monitoring in evaluating the dorsal language white matter pathway. Hum Brain Mapp. 2017;38:1977-1991.
- 32. Ookawa S, Enatsu R, Kanno A, et al. Frontal fibers connecting the superior frontal gyrus to Broca area: a corticocortical evoked potential study. World Neurosurg. 2017;107:239-248.
- Nakae T, Matsumoto R, Kunieda T, et al. Connectivity gradient in the human left inferior frontal gyrus: intraoperative cortico-cortical evoked potential study. *Cerebr Cortex*. 2020;30:4633-4650.
- 34. Cattaneo L, Giampiccolo D, Meneghelli P, Tramontano V, Sala F. Cortico-cortical connectivity between the superior and inferior parietal lobules and the motor cortex assessed by intraoperative dual cortical stimulation. Brain Stimul. 2020;13:819-831.
- 35. Saito T, Muragaki Y, Tamura M, et al. Monitoring cortico-cortical evoked potentials using only two 6-strand strip electrodes for gliomas extending to the dominant side of frontal operculum during one-step tumor removal surgery. World Neurosurg. 2022;165:e732-e742.
- 36. Ishankulov T, Danilov G, Pitskhelauri D, et al. Prediction of postoperative speech dysfunction based on cortico-cortical evoked potentials and machine learning. Stud Health Technol Inform. 2022; 289:33-36.
- 37. Vega-Zelaya L, Pulido P, Sola RG, Pastor J. Intraoperative cortico-cortical evoked potentials for monitoring language function during brain tumor resection in anesthetized patients. J Integr Neurosci. 2023;22:17.
- 38. Hu L, Mouraux A, Hu Y, Iannetti GD. A novel approach for enhancing the signal-to-noise ratio and detecting automatically event-related potentials (ERPs) in single trials. Neuroimage. 2010;50: 99-111.
- Lorch MP. The long view of language localization. Front Neuroanat. 2019;13:52.
- 40. Finger S. Chapter 10: the birth of localization theory. Handb Clin Neurol. 2010;95:117-128.
- Rahimpour S, Haglund MM, Friedman AH, Duffau H. History of awake mapping and speech and language localization: from modules to networks. Neurosurg Focus. 2019;47:E4.
- Tremblay P, Dick AS. Broca and Wernicke are dead, or moving past the classic model of language neurobiology. Brain Lang. 2016;162:60-71.
- Chang EF, Raygor KP, Berger MS. Contemporary model of language organization: an overview for neurosurgeons. J Neurosurg. 2015;122:250-261.

CCEPS IN ELOQUENT BRAIN TUMOR SURGERY

- Hickok G. The dual stream model of speech and language processing. Handb Clin Neurol. 2022;185: 57-69.
- Hickok G, Poeppel D. The cortical organization of speech processing. Nat Rev Neurosci. 2007;8: 393-402.
- Catani M. The connectional anatomy of the temporal lobe. Handb Clin Neurol. 2022;187:3-16.
- Hickok G, Poeppel D. Dorsal and ventral streams: a framework for understanding aspects of the functional anatomy of language. *Cognition*. 2004; 92:67-99.
- 48. DE Benedictis A, Marras CE, Petit L, Sarubbo S. The inferior fronto-occipital fascicle: a century of controversies from anatomy theaters to operative neurosurgery. J Neurosurg Sci. 2022;65:605-615.
- 49. Zigiotto L, Vavassori L, Annicchiarico L, et al. Segregated circuits for phonemic and semantic fluency: a novel patient-tailored disconnection study. Neuroimage Clin. 2022;36:103149.
- 50. Fujii M, Maesawa S, Motomura K, et al. Intraoperative subcortical mapping of a languageassociated deep frontal tract connecting the superior frontal gyrus to broca's area in the dominant hemisphere of patients with glioma. J Neurosurg. 2015;122:1390-1396.
- Fernández L, Velásquez C, García Porrero JA, de Lucas EM, Martino J. Heschl's gyrus fiber intersection area: a new insight on the connectivity of the auditory-language hub. Neurosurg Focus. 2020; 48:E7.
- Ivanova MV, Isaev DY, Dragoy OV, et al. Diffusiontensor imaging of major white matter tracts and their role in language processing in aphasia. Cortex. 2016;85:165-181.
- 53. Boulogne S, Andre-Obadia N, Kimiskidis VK, Ryvlin P, Rheims S. Cortico-cortical and motor

evoked potentials to single and paired-pulse stimuli: an exploratory transcranial magnetic and intracranial electric brain stimulation study. Hum Brain Mapp. 2016;37:3767-3778.

- 54. Zacà D, Corsini F, Rozzanigo U, et al. Wholebrain network connectivity underlying the human speech articulation as emerged integrating direct electric stimulation, resting state FMRI and tractography. Front Hum Neurosci. 2018;12:405.
- Sporns O. Network attributes for segregation and integration in the human brain. Curr Opin Neurobiol. 2013;23:162-171.
- 56. Fukushima M, Betzel RF, He Y, van den Heuvel MP, Zuo X-N, Sporns O. Structure—function relationships during segregated and integrated network states of human brain functional connectivity. Brain Struct Funct. 2018;223:1091-1106.
- 57. van den Heuvel MP, Mandl RCW, Kahn RS, Hulshoff Pol HE. Functionally linked resting-state networks reflect the underlying structural connectivity architecture of the human brain. Hum Brain Mapp. 2009;30:3127-3141.
- Barbas H, García-Cabezas MÁ. How the prefrontal executive got its stripes. Curr Opin Neurobiol. 2016; 40:125-134.
- 59. Gerritsen JKW, Arends L, Klimek M, Dirven CMF, Vincent AJ-PE. Impact of intraoperative stimulation mapping on high-grade glioma surgery outcome: a meta-analysis. Acta Neurochir. 2019;161: 99-107.
- 60. Umana GE, Scalia G, Graziano F, et al. Navigated transcranial magnetic stimulation motor mapping usefulness in the surgical management of patients affected by brain tumors in eloquent areas: a systematic review and meta-analysis. Front Neurol. 2021;12:644198.

- 61. Neuloh G, Koht A, Tate MC. Intraoperative neurophysiologic monitoring during surgery for supratentorial mass lesions. In: Monitoring the Nervous System for Anesthesiologists and Other Health Care Professionals. Cham: Springer International Publishing; 2017:377-383.
- 62. Matsumoto R, Kunieda T. Cortico-cortical evoked potential mapping. In: Lhatoo SD, Kahane P, Lüders HO, eds. Invasive Studies of the Human Epileptic Brain: principles and practice of invasive brain recordings and stimulation in epilepsy (Part IV: Human brain mapping, Chapter 32). London Mills, IL: Oxford University Press; 2018:431-452.
- 63. Silverstein BH, Asano E, Sugiura A, Sonoda M, Lee M-H, Jeong J-W. Dynamic tractography: integrating cortico-cortical evoked potentials and diffusion imaging. Neuroimage. 2020;215:116763.
- 64. Conner CR, Ellmore TM, DiSano MA, Pieters TA, Potter AW, Tandon N. Anatomic and electrophysiologic connectivity of the language system: a combined DTI-CCEP study. Comput Biol Med. 2011;41:1100-1109.

Conflict of interest statement: The authors declare that the article content was composed in the absence of any commercial or financial relationships that could be construed as a potential conflict of interest.

Received 29 August 2023; accepted 5 October 2023

Citation: World Neurosurg. (2024) 181:38-51. https://doi.org/10.1016/j.wneu.2023.10.028

Journal homepage: www.journals.elsevier.com/worldneurosurgery

Available online: www.sciencedirect.com

1878-8750/© 2023 The Author(s). Published by Elsevier Inc. This is an open access article under the CC BY-NC-ND license (http://creativecommons.org/licenses/by-nc-nd/4.0/).