CASE REPORT

PACE willey

Management of a patient with multiple device replacements and extractions: When the leadless pacemaker is a viable solution

Giuseppe Coppola MD, PhD¹ Cristina Madaudo MD¹ 💿 👘 Emanuele Castelluccio MD¹

Revised: 25 August 2022

Gianfranco Ciaramitaro MD¹ O Leandro Di Caccamo MD¹ | Gabriella Testa MD¹ Guglielmo Rizzuti MD¹ Salvatore Torre MD² Giuseppina Novo MD, PhD¹ | Alfredo Ruggero Galassi MD¹ | Egle Corrado MD, PhD¹

¹U.O.C. Cardiologia, AOUP "P. Giaccone", Università, degli, Studi di Palermo, Via del Vespro 129, Palermo, Italia

²Unit of Cardiac Surgery, University Hospital "Paolo Giaccone", University of Palermo, Via del Vespro 129, Palermo, Italia

Correspondence Cristina Madaudo, U.O.C. Cardiologia, Azienda Ospedaliera Universitaria Policlinico Paolo Giaccone, Via del Vespro, 129, Palermo IT 90127, Italy.

Email: cristina.madaudo@gmail.com

Correction added on Nov 23, 2022, after first online publication: CRUI-CARE funding statement has been added.

1 | INTRODUCTION

Leadless pacemakers (LPs) have shown a high profile of safety and efficacy.¹⁻³ They may offer new opportunities for patients with previous infections, device extraction and more generally, for fragile and older patients.4-6

This case report describes a management strategy of a patient with a history of multiple previous device replacements, extractions, and malfunction of conventional transvenous systems, who underwent a successful LP implantation.

1.1 | Case report

A 45-year-old woman with a history of congenital atrioventricular (AV) block, who had a dual chamber pacemaker (PM) implanted at the age of

Abbrevaitions: AV, atrioventricular: LPs, leadless pacemakers: MI, mitralic insufficiency: PM, pacemaker; SVC, superior vena cava; TV, tricuspid valve TV.

16 with 3 PM replacements for battery depletion and a previous atrial lead previously abandoned due to capture/sensing defects, was admitted to our emergency care unit because of symptomatic bradycardia. The PM follow-up revealed high values of ventricular pacing threshold, with an increase of right ventricle lead impedance and sporadic capture defects, so the patient was admitted to our operative unit for leads extractions, device extraction and reimplantation, procedure recommended especially in young patients (Figure 1A)⁷; at that time patient was in junctional rhythm on ECG, the atrial lead showed very high thresholds of pacing, normal impedance and very low P wave sensitivity probably suitable for atrial silence/paralysis. The echo examination showed a mild reduction of ejection fraction (EF = 50%), mild mitralic insufficiency (MI), mild dilation of the right ventricle with preserved systolic longitudinal function and severe tricuspid insufficiency (PISA 9.5 mm, EROA 0.56 cm, VR 55 ml) with flap coaptation deficiency due to dilatation of the valvular ring, the patient refused surgical evaluation. There were three leads, two atrial, and one ventricular. After

This is an open access article under the terms of the Creative Commons Attribution-NonCommercial License, which permits use, distribution and reproduction in any medium, provided the original work is properly cited and is not used for commercial purposes. @ 2022 The Authors. Pacing and Clinical Electrophysiology published by Wiley Periodicals LLC.

Abstract

Leadless pacemaker (LPs) is a safe device and the implantation rates of this device is increasing. The device extraction and replacement are today a challenging procedures especially in case of infections, fragile and older patients or in unfavorable venous anatomy; LPs can be a valid alternative strategy in these cases. We report a case of management of a patient with multiple previous device replacements and extractions, with malfunction of transvenous pacemaker and with a fibrous membrane between the walls of the ventricular lead and the superior vena cava (SVC), who underwent a successful LP implantation.

KEYWORDS

avblock, leadless, micra, pacemaker, pacing

1

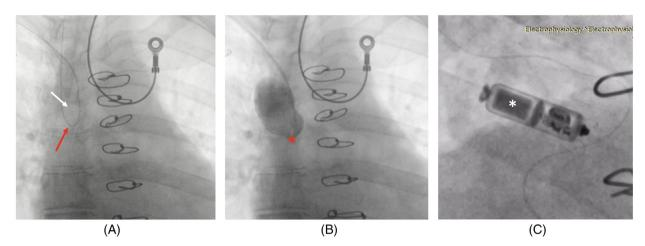

FIGURE 1 (A-C) Pacemaker implantation. (A) Obstruction to the passage of the guide into the superior vena cava (white arrow) with folded guide (red arrow). (B) Fibrous sleeve at the level of the atrio-caval junction (red asterisk). (C) Leadless pacemaker (white asterisk) released in septal position [Color figure can be viewed at wileyonlinelibrary.com]

temporary pacing electrode insertion and two atrial lead extraction, the attempt of ventricular lead extraction, laser-guided, was difficult and the procedure was stopped. After a couple of hours, the patient developed hemodynamic instability and a promptly echocardiogram showed the presence of pericardial effusion. An urgent pericardial drainage was performed and an epicardial lead for temporary pacing was placed in by sternotomy. After 8 days, an attempt to implant a PM via the right transvenous subclavian vein failed; the venography showed the presence of a fibrous membrane (Figure 1B), probably a massive adhesion between the walls of the ventricular lead implanted 28 years earlier and the superior vena cava (SVC), at the level of the atrio-caval junction with very slow outflow of the contrast medium. So, we decided to implant a single-chamber LPs (Micra TPS, Medtronic Inc.). A 23F Medtronic Micra delivery catheter was inserted through the right femoral vein and advanced across the tricuspid valve (TV) to the right ventricular apical-septum (Figure 1C). The pacing threshold and R wave sensing (1.1 V at 0.24 ms) were considered adequate and the PM was released. The day after procedure, a device interrogation showed stable electrical parameters. The postoperative period was uncomplicated.

2 | DISCUSSION

The Micra Pacing Study¹ excluded the patients with an existing pacemaker or implantable cardioverter-defibrillator. Nevertheless, Zucchelli et al., showed that a Micra implant is feasible and safe, even in patients who previously underwent device extraction, and there are no significant differences in implanting a Micra after extraction or as first line pacing therapy.⁸ In our case, awaiting permanent PM, to avoid symptomatic junctional bradycardia we placed an epicardial lead, but previous studies showed the feasibility of a LPs even with an intracardiac temporary pacing lead.^{6,9-12} The presence of a lead screwed in the right ventricle may affect the maneuverability of the delivery system. However, the safety and the acute success rate seemed not to be compromised.^{6,12} Moreover, data from the Micra post-approval registry have shown the feasibility and safety of leadless PM implantation in patients with prior device infections. More than 35% (39/105 patients with prior extraction) of the studied patients received the Micra PM on the same day as the extraction procedure.⁶ The small size, the reduced exposure to bacteria because of intracardiac positioning, and the possible partial or complete Micra fibrous encapsulation may explain the limited infection risk in cases of leadless PM.⁶ The obstruction of the access veins after PM is widely spread in the scientific literature. The presence of multiple pacing leads is related with a higher risk of venous obstruction. In our patient, the fibrous membrane was a massive adhesion formed between the walls of the SVC and the leads implanted 28 years earlier. A site where fibrotic adherence is frequently described is the SVC (66%).¹³ In these cases, implantation of a Micra PM via femoral access can avoid SVC obstruction. Our patient presented a tricuspid valve insufficiency. An intracardiac device such as leadless PM may theoretically avoid interaction with the tricuspid valve. Beurskens et al.,¹⁴⁻¹⁶ reported a study of the impact of LPs on cardiac and valvular structure and function, showing LP therapy was unexpectedly associated with an increase in TV dysfunction, comparable to changes seen in patients with DDD transvenous pacemaker systems.

3 | CONCLUSION

Leadless pacing is an available alternative to epicardial pacemaker leads in patients with unfavorable venous anatomy or more generally, following a device extraction.

To date, the mechanism of interference with the tricuspid valve and the role of the LPs in the patients with mitral regurgitation is not clear. Further study is needed to address this topic.

ACKNOWLEDGMENT

Open Access Funding provided by Universita degli Studi di Palermo within the CRUI-CARE Agreement.

ORCID

Gianfranco Ciaramitaro MD https://orcid.org/0000-0002-5099-8708

Cristina Madaudo MD D https://orcid.org/0000-0002-9151-4335

REFERENCES

- 1. Reynolds DW, Ritter P. A leadless intracardiac transcatheter pacing system. *N Engl J Med.* 2016;374:2604-2605.
- El-Chami MF, Al-Samadi F, Clementy N, et al. Updated performance of the micra transcatheter pacemaker in the real-world setting: a comparison to the investigational study and a transvenous historical control. *Heart Rhythm.* 2018;15:1800-1807.
- Duray GZ, Ritter P, El-Chami M, et al. Long-term performance of a transcatheter pacing system: 12 month results from the micra transcatheter pacing study. *Heart Rhythm*. 2017;14:702-709.
- El-Chami MF, Clementy N, Garweg C, et al. Leadless pacemaker implantation in hemodialysis patients: experience with the micra transcatheter pacemaker. JACC Clin Electrophysiol. 2019;5:162-170. doi:10. 1016/j.jacep.2018.12.008
- Barletta V, Zucchelli G, Parollo M, et al. Leadless pacing in the elderly: never too old for something new. *Monaldi Arch Chest Dis.* 2020;90. doi:10.4081/monaldi.2020.1255
- El-Chami MF, Johansen JB, Zaidi A, et al. Leadless pacemaker implant in patients with pre-existing infections: results from the micra postapproval registry. J Cardiovasc Electrophysiol. 2019;30:569-574.
- Kusumoto FM, Schoenfeld MH, Wilkoff BL, et al. 2017 HRS expert consensus statement on cardiovascular implantable electronic device lead management and extraction. *Heart Rhythm*. 2017;14:e503-e551. doi:10.1016/j.hrthm.2017.09.001
- Zucchelli G, Barletta V, Della Tommasina V, et al. Micra pacemaker implant after cardiac implantable electronic device extraction: feasibility and long-term outcomes. *Europace*. 2019;21:1229-1236. doi:10. 1093/europace/euz160
- Kypta A, Blessberger H, Kammler J, et al. Leadless cardiac pacemaker implantation after lead extraction in patients with severe device 1067 infection. J Cardiovasc Electrophysiol. 2016;27:1071.

- 10. Higuchi S, Okada A, Shoda M, et al. Leadless cardiac pacemaker implantations after infected pacemaker system removals in octogenarians. *J Geriatr Cardiol*. 2021;18:505-513. Jul 28.
- Gonzales H, Richardson TD, Montgomery JA, Crossley GH, Ellis CR. Comparison of leadless pacing and temporary externalized pacing following cardiac implanted device extraction. J Innov Card Rhythm Manag. 2019;10:3930-3936. Dec 15.
- Beurskens NEG, Tjong FVY, Dasselaar KJ, Kuijt WJ, Wilde AAM, Knops RE. Leadless pacemaker implantation after explantation of infected conventional pacemaker systems: a viable solution? *Heart Rhythm*. 2019;16:66-71. doi:10.1016/j.hrthm.2018.07.006
- Segreti L, Di Cori A, Soldati E, et al. Major predictors of fibrous adherences in transvenous implantable cardioverter-defibrillator lead extraction. *Heart Rhythm.* 2014;11:2196-2201. doi:10.1016/j.hrthm. 2014.08.011 Epub 2014 Aug 8
- Arkles JS, Epstein AE. Leadless pacemakers and the tricuspid valve: can you believe it? Can this be true? *Circ Arrhythm Electrophysiol*. 2019;12:e007375. doi:10.1161/CIRCEP.119.007375
- Beurskens NEG, Tjong FVY, de Bruin-Bon RHA, et al. Impact of leadless pacemaker therapy on cardiac and atrioventricular valve function through 12 months of follow-up. *Circ Arrhythm Electrophysiol*. 2019;12:e007124. doi:10.1161/CIRCEP.118.007124
- Theis C, Huber C, Kaesemann P, et al. Implantation of leadless pacing systems in patients early after tricuspid valve surgery: a feasible option. *Pacing Clin Electrophysiol*. 2020 Dec;43:1486-1490. doi:10. 1111/pace.14069

How to cite this article: Coppola G, Ciaramitaro G, Madaudo C, et al. Management of a patient with multiple device replacements and extractions: When the leadless pacemaker is a viable solution. *Pacing Clin Electrophysiol*. 2022;1-3. https://doi.org/10.1111/pace.14605